homme 41 ans quel diagnostic portez vous et comment allez vous conduire le bilan d'imagerie pour en préciser la cause ?



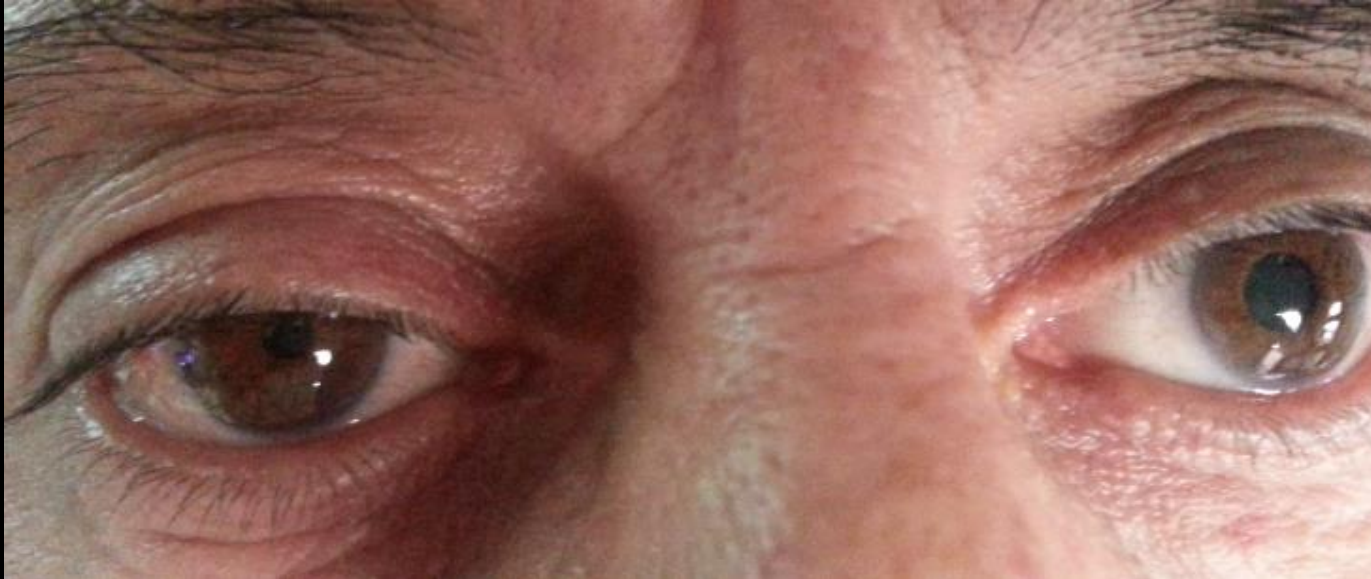

il s'agit bien sur d'un syndrome de Claude Bernard- Horner



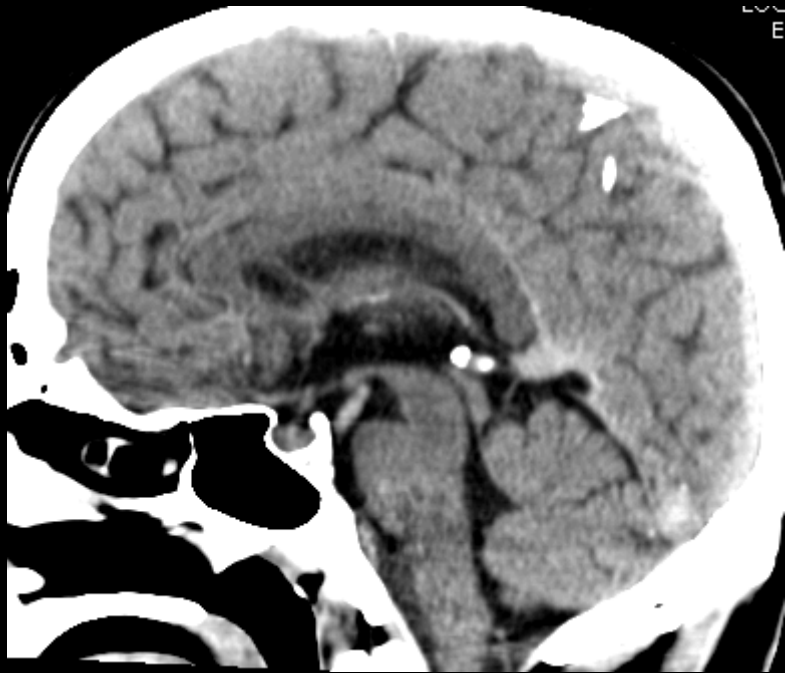

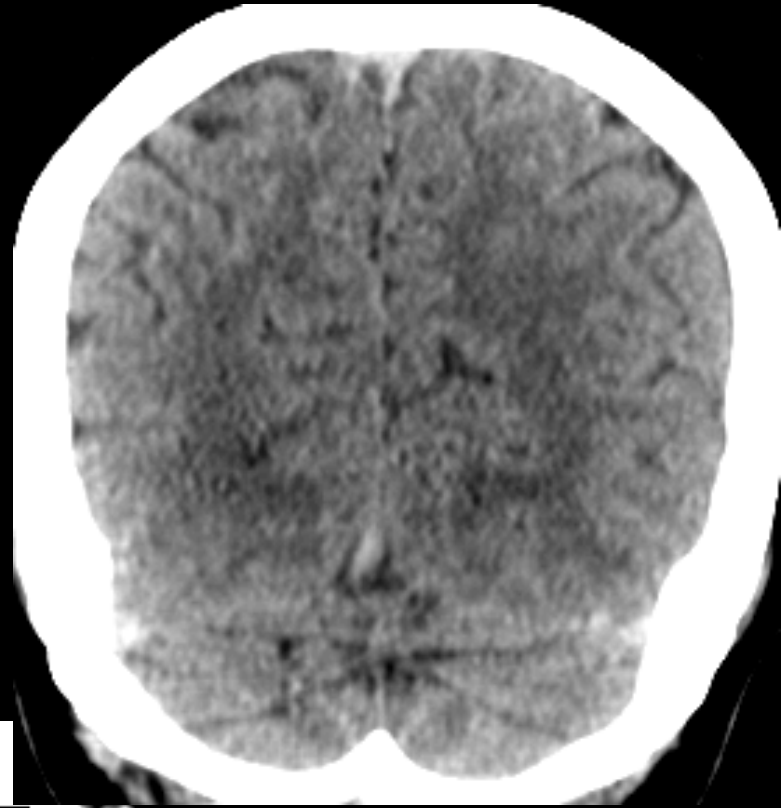

Scanner cérébral sans IV



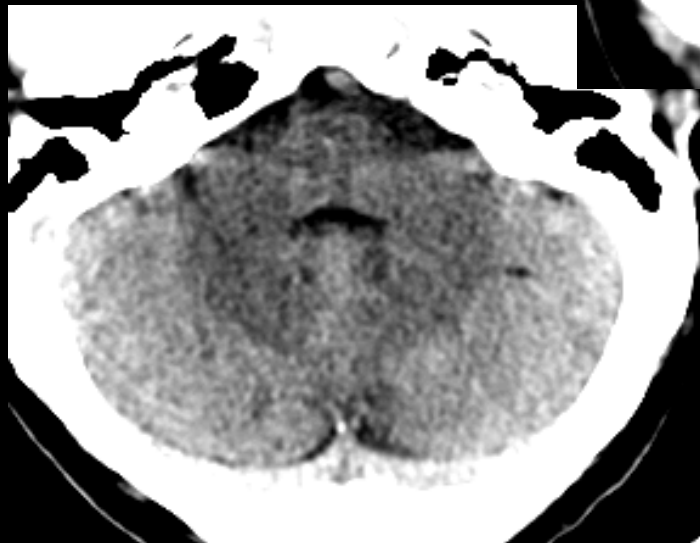

Angioscanner TSA



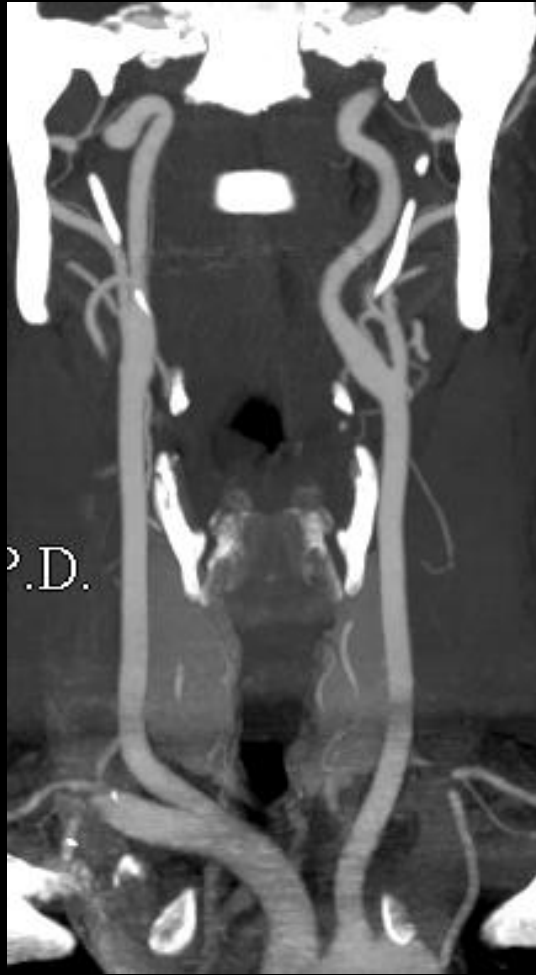

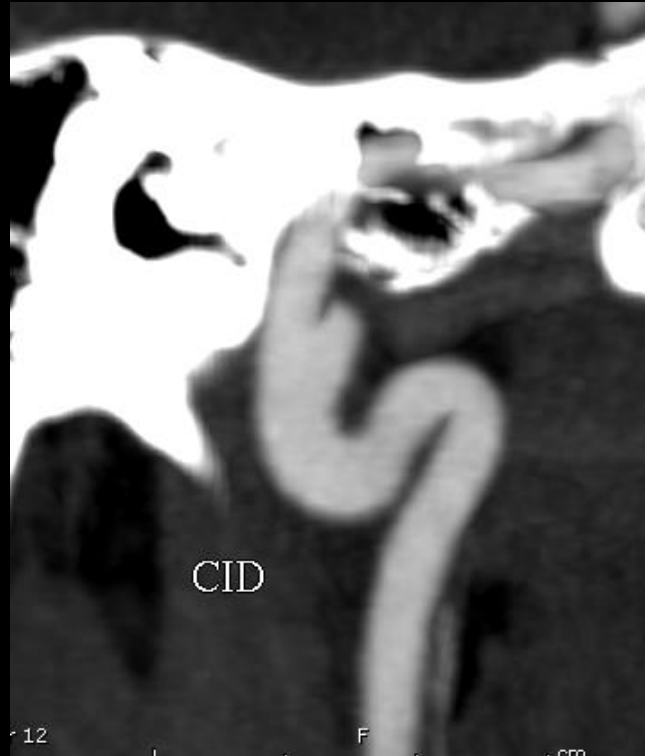

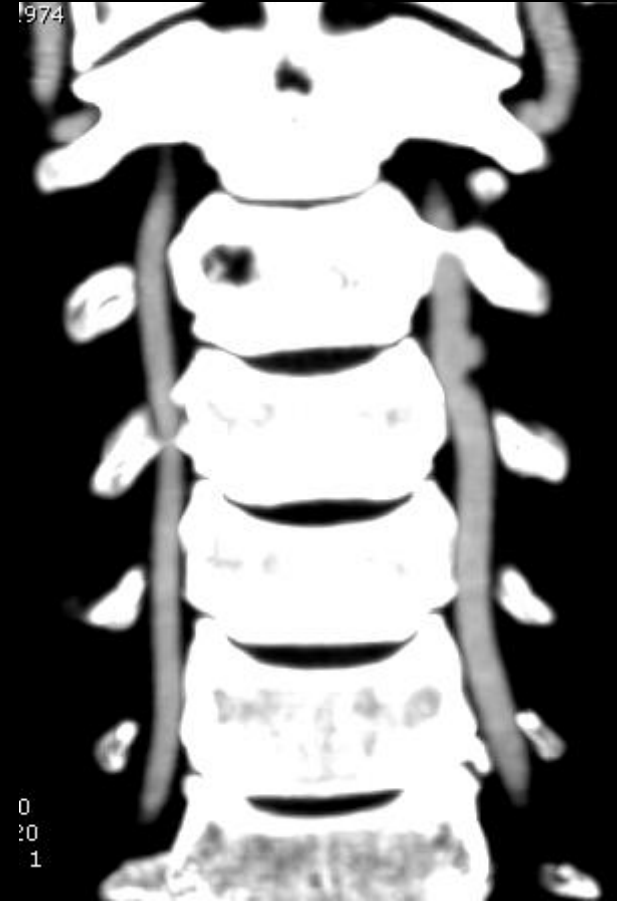

→ Pseudo anévrysmes sur probables stigmates de dissections de l'ACI droite sous pétreuse et du segment V2 de l'artère vertébrale gauche

→ Pathologie vasculaire sous jacente à type de dysplasie fibromusculaire artérielle ?

Contrôle par IRM

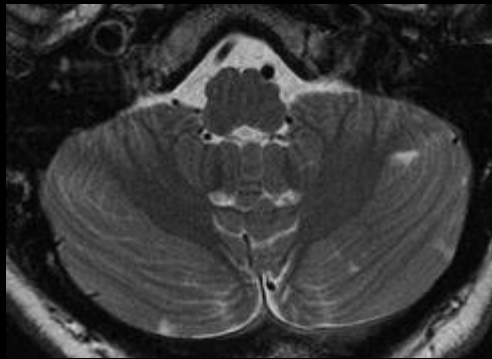

T2

Diffusion



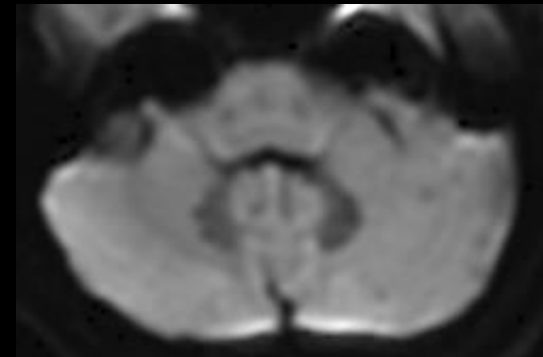

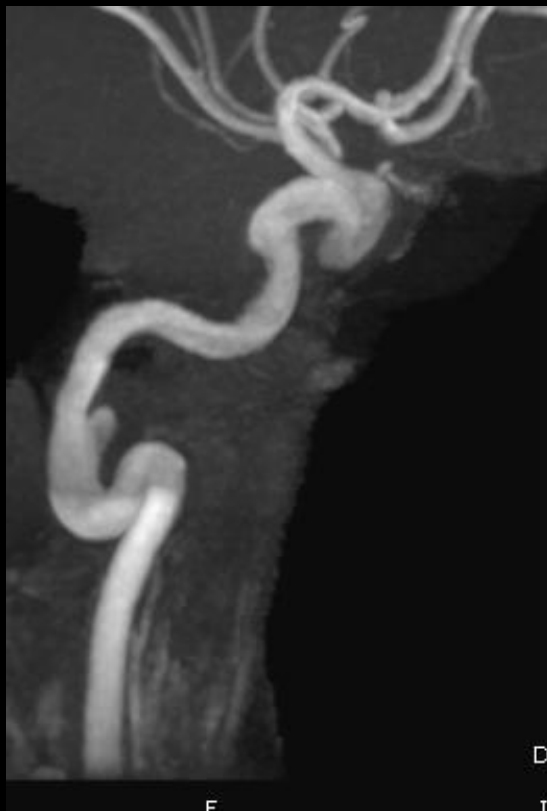

3D TOF



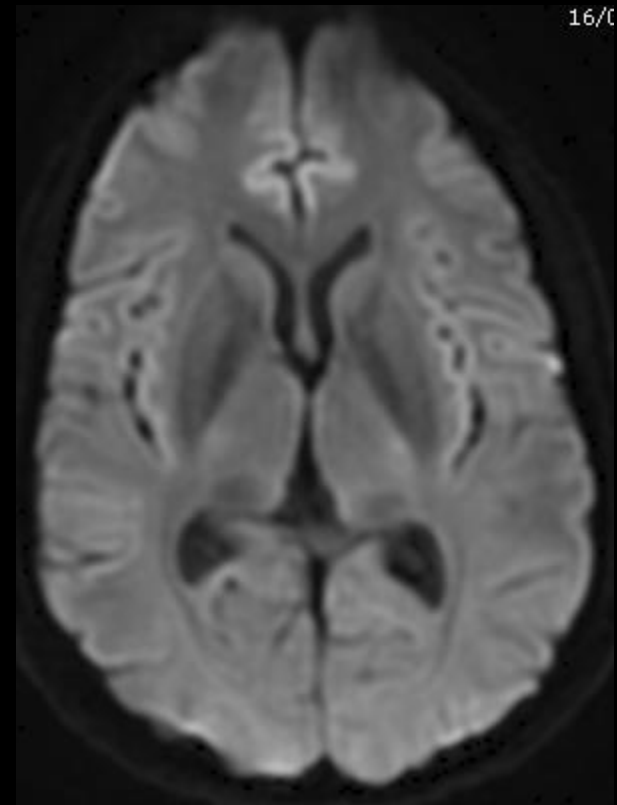

Syndrome de Claude Bernard-Horner

- Ptosis
- Myosis
- Énophthalmie
- Autres :
 - Anhidrose
 - Troubles de la sécrétion lacrymale : larmoiement
 - Troubles de l'accommodation
 - Hémiatrophie de la face
 - Alopécie unilatérale



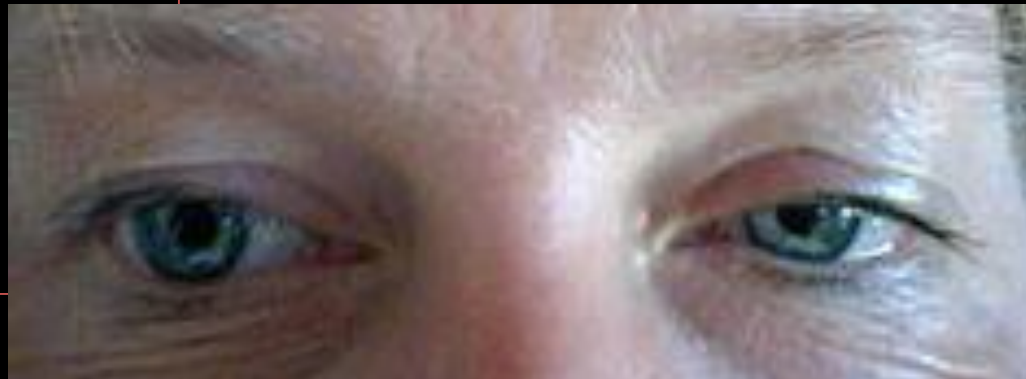

Physiopathologie

- Système nerveux végétatif

➤ Système (ortho)sympathique : "**fight or flight**"

Ergotrope = augmente le niveau d'activité

Organisation pseudo métamérique

➤ Système parasympathique : "**rest or digest**"

Trophotrope = fonctions métaboliques, restauration d'énergie

Organisation bi polaire

→ Paires crâniennes III, VII, IX et X

→ Racines sacrées S2, S3 et S4

	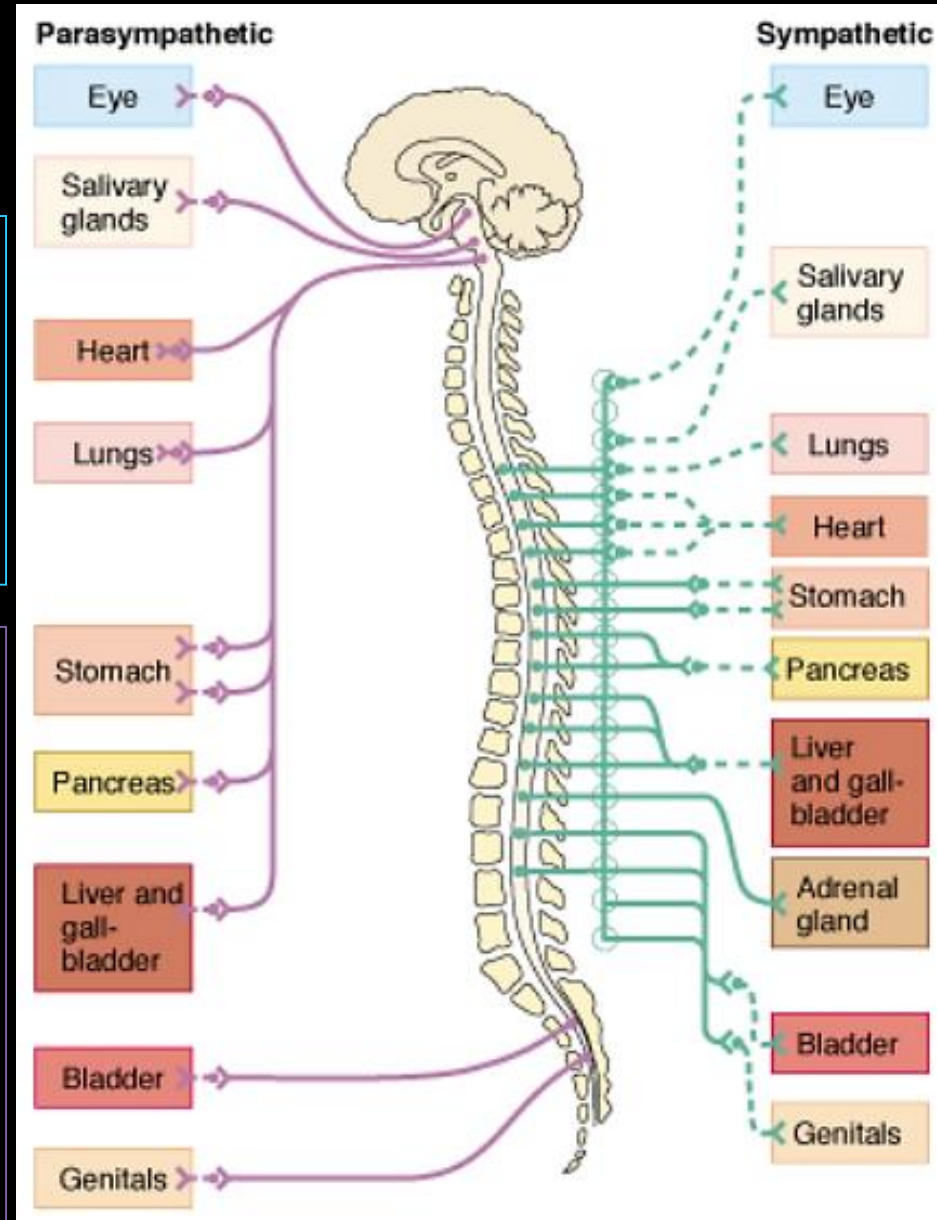 Parasympathetic Response "Rest and Digest"	Sympathetic Response "Fight or Flight"
Heart (baroreflex)	Decreased heart rate Cardiac output decreases	Increased rate and strength of contraction Cardiac output increases
Lung Bronchioles	Constriction	Dilation
Liver Glycogen	No effect	Glycogen breakdown Blood glucose increases
Fat tissue	No effect	Breakdown of fat Blood fatty acids increase
Basal Metabolism	No effect	Increases ~ 2X
Stomach	Increased secretion of HCl & digestive enzymes Increased motility	Decreased secretion Decreased motility
Intestine	Increased secretion of HCl & digestive enzymes Increased motility	Decreased secretion Decreased motility
Urinary bladder	Relaxes sphincter Detrusor muscle contracts Urination promoted	Constricts sphincter Relaxes detrusor Urination inhibited
Rectum	Relaxes sphincter Contracts wall muscles Defecation promoted	Constricts sphincter Relaxes wall muscles Defecation inhibited
Eye	Iris constricts Adjusts for near vision	Iris dilates Adjusts for far vision
Male Sex Organs	Promotes erection	Promotes ejaculation

Physiopathologie



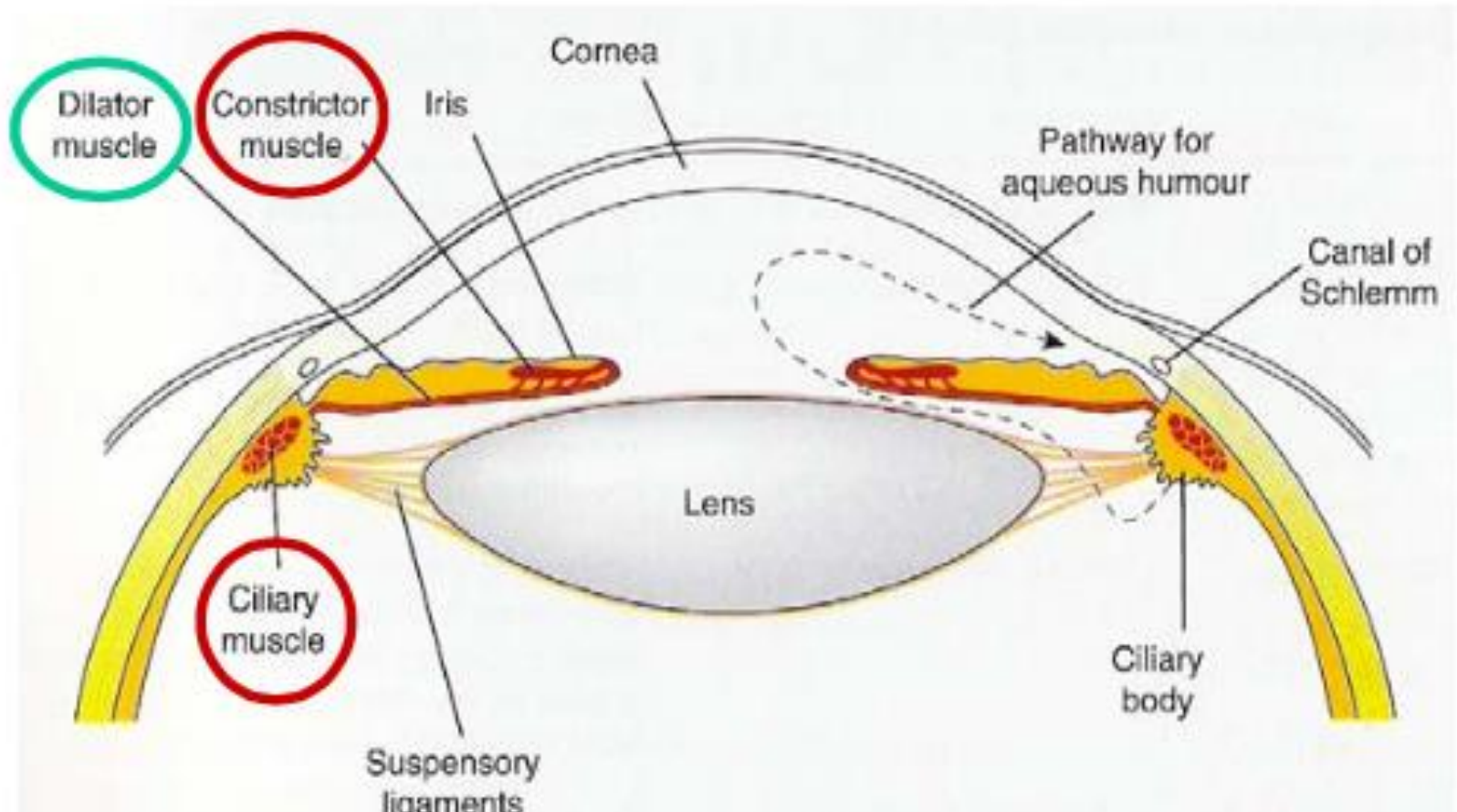

Parasympathetic Innervation



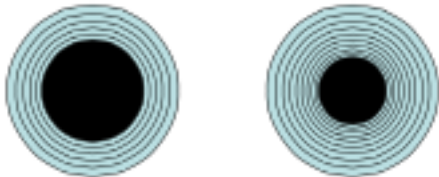

Sympathetic Innervation

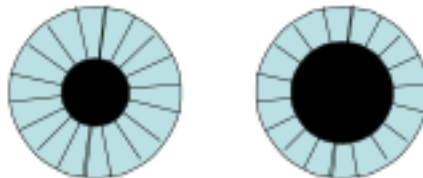

Anatomie



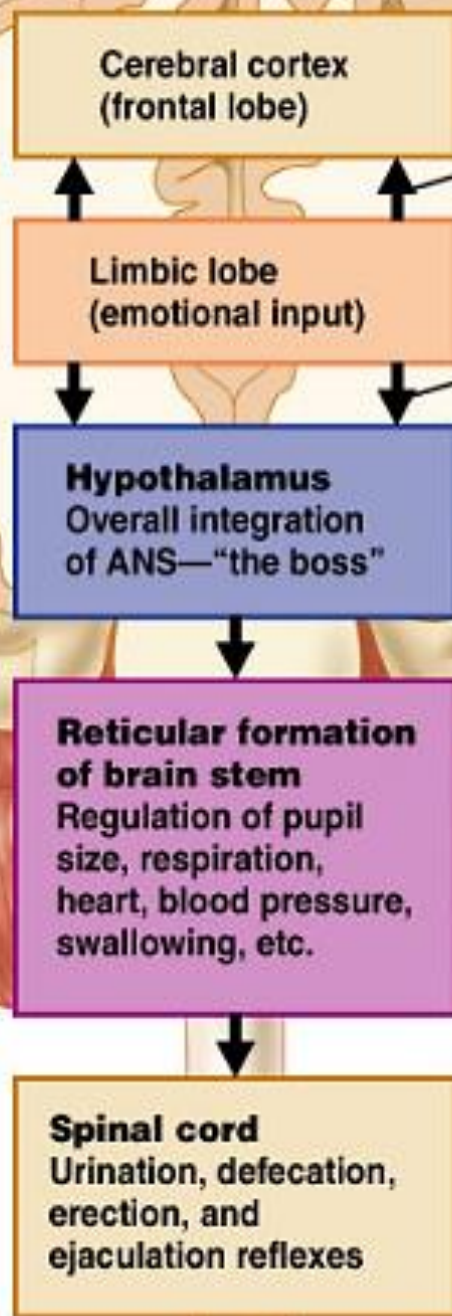

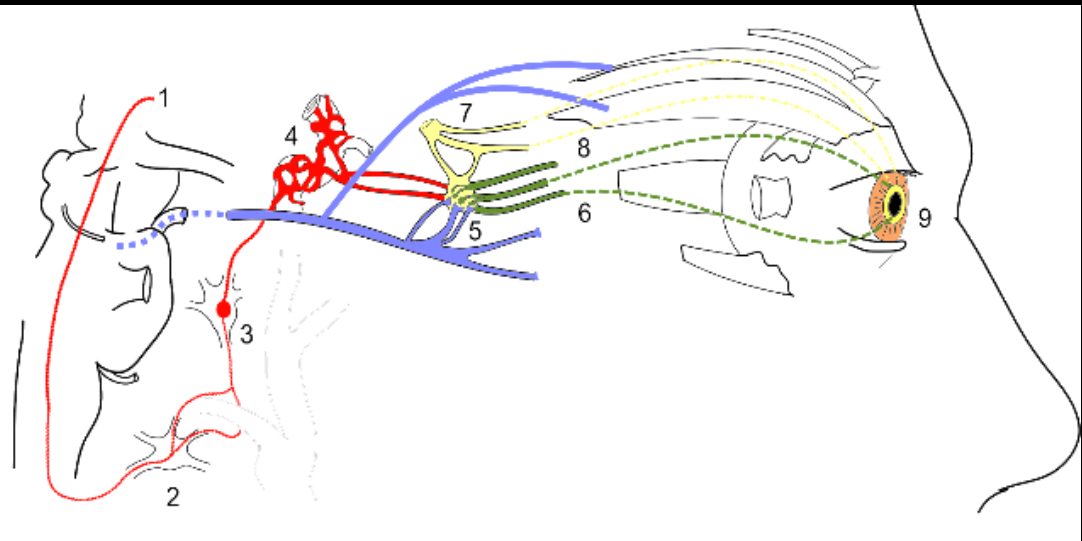

[S.93

Système nerveux végétatif
Centres ortho - sympathiques médullaires



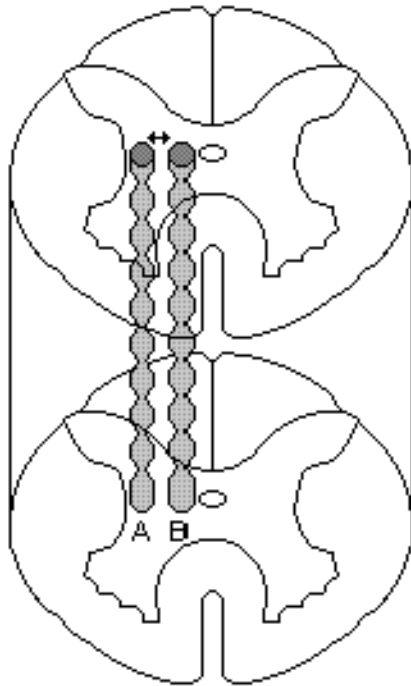

A : Colonne intermédiaire - latérale. B : Colonne intermédiaire - médiale.
(noter les cellules intercalées entre les deux colonnes - ↔ -)



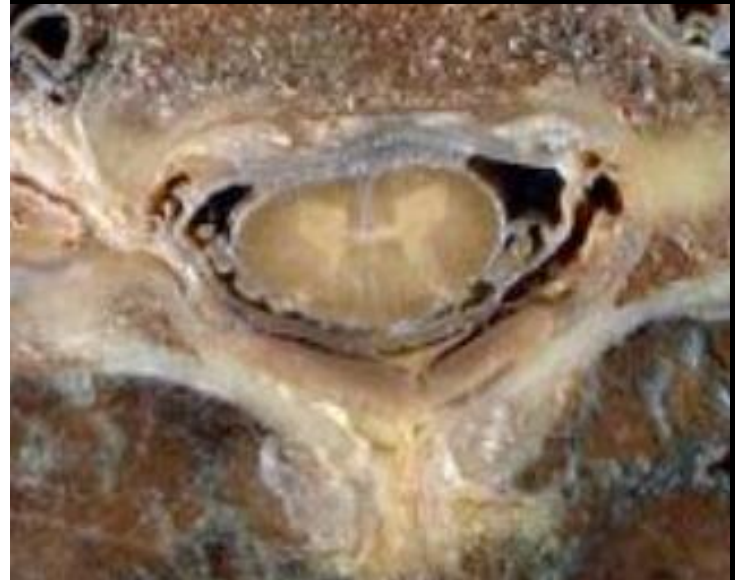

Anatomie



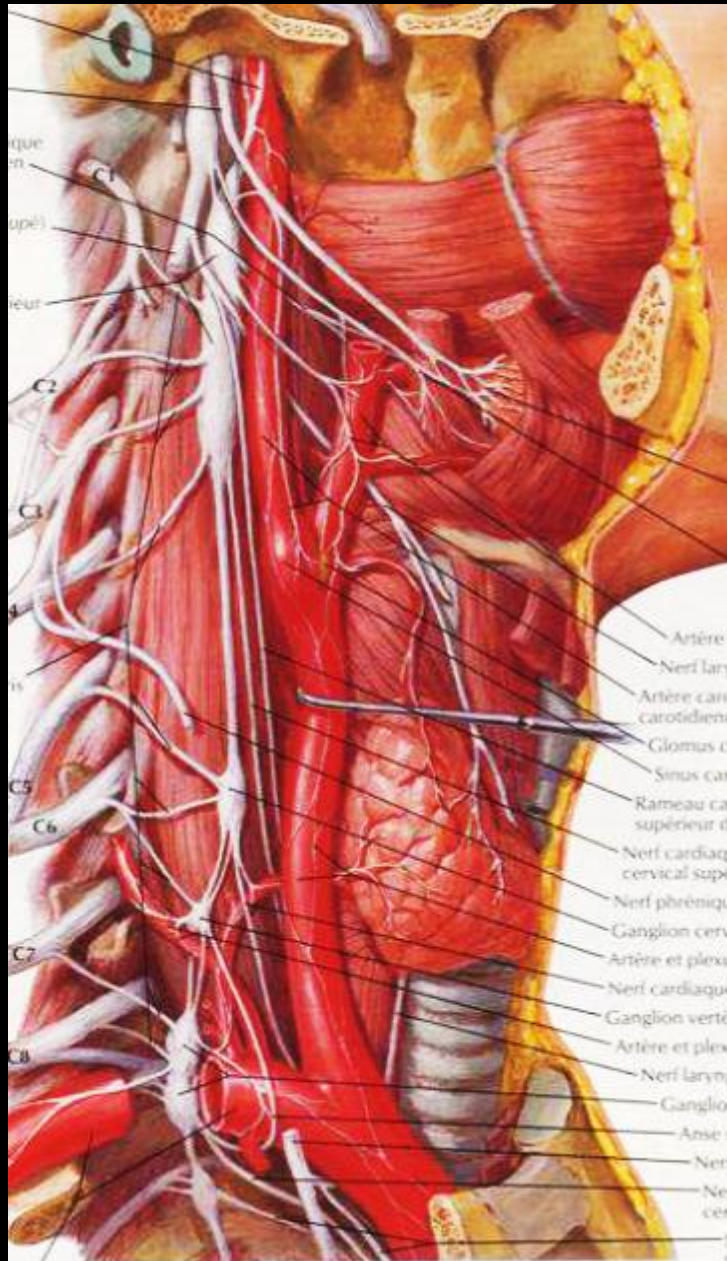

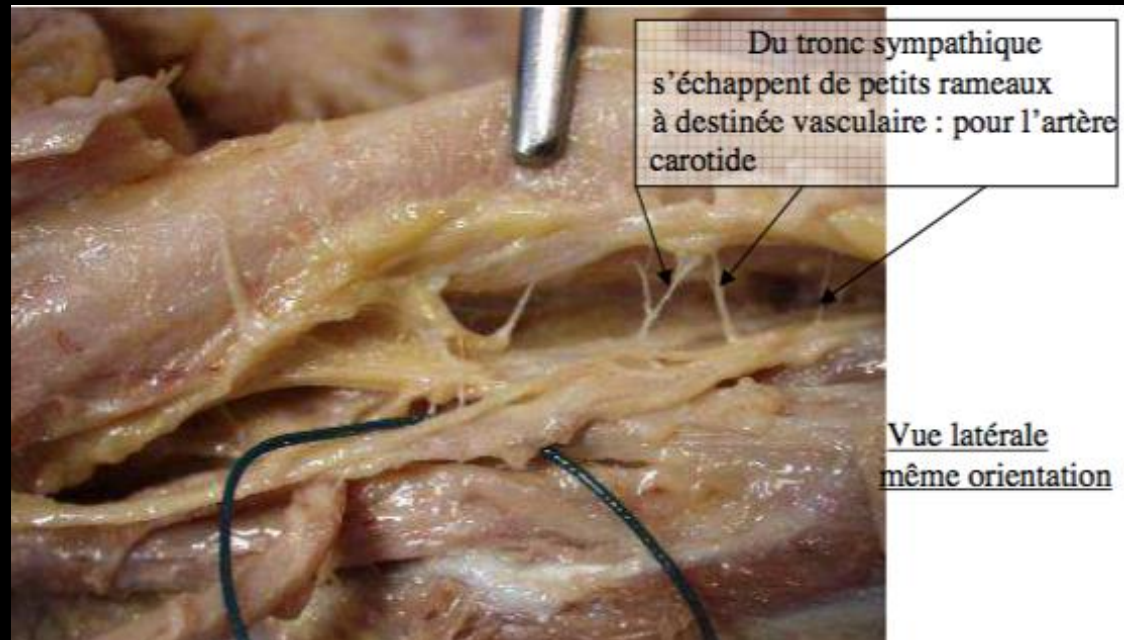

Netter

La chaîne sympathique cervicale, Mémoire V.Veto,
Laboratoire d'anatomie de la faculté de médecine de Nantes

Cas cliniques

place de l'imagerie dans le diagnostic étiologique d'un syndrome de

Claude Bernard-Horner, en fonction du siège et de la cause

Femme de 30 ans, claudication horner droit et cervicalgies depuis 15 jours dans un contexte de post partum

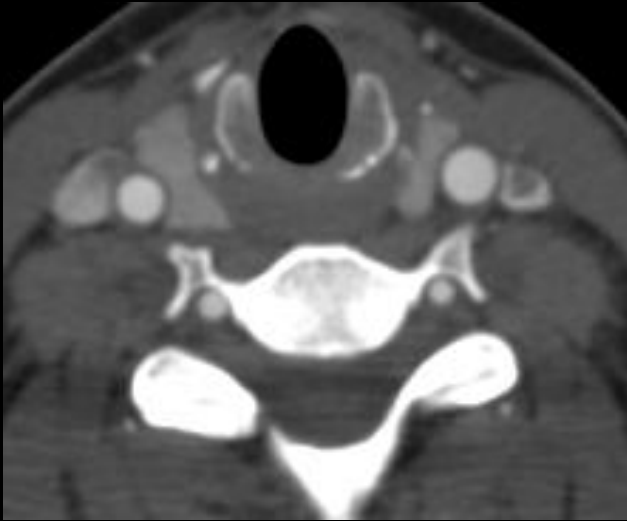

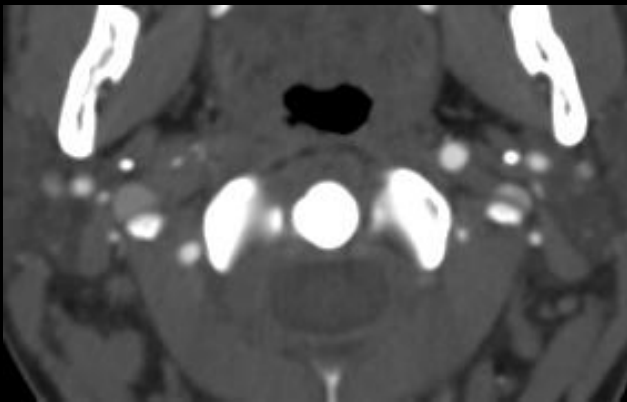

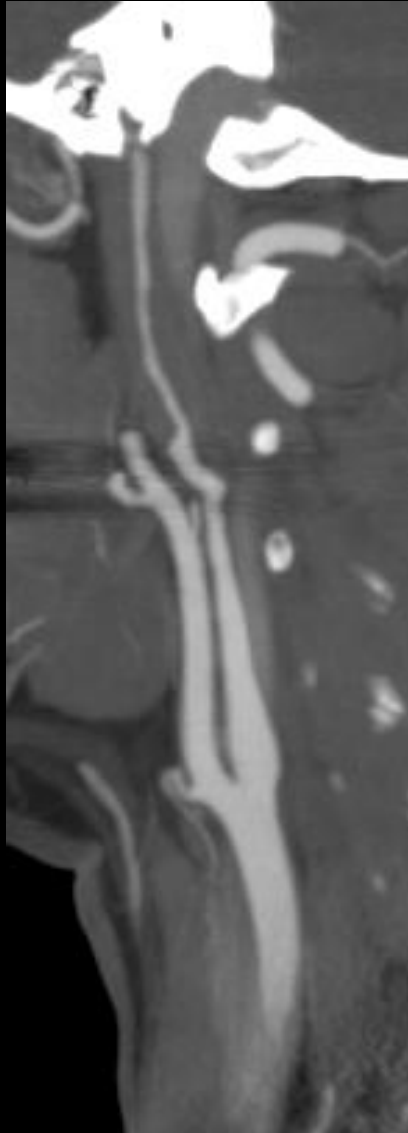

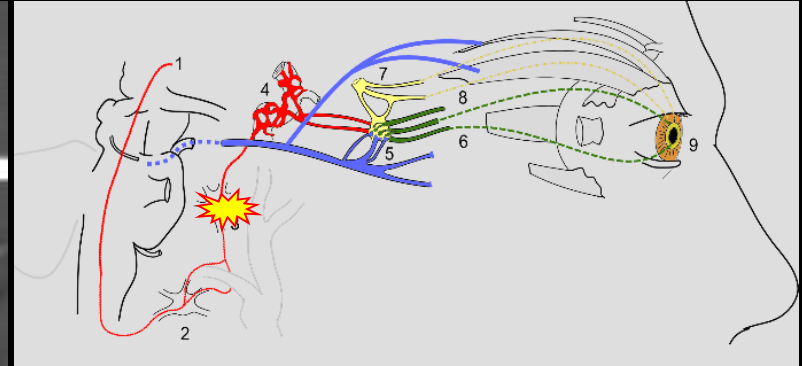

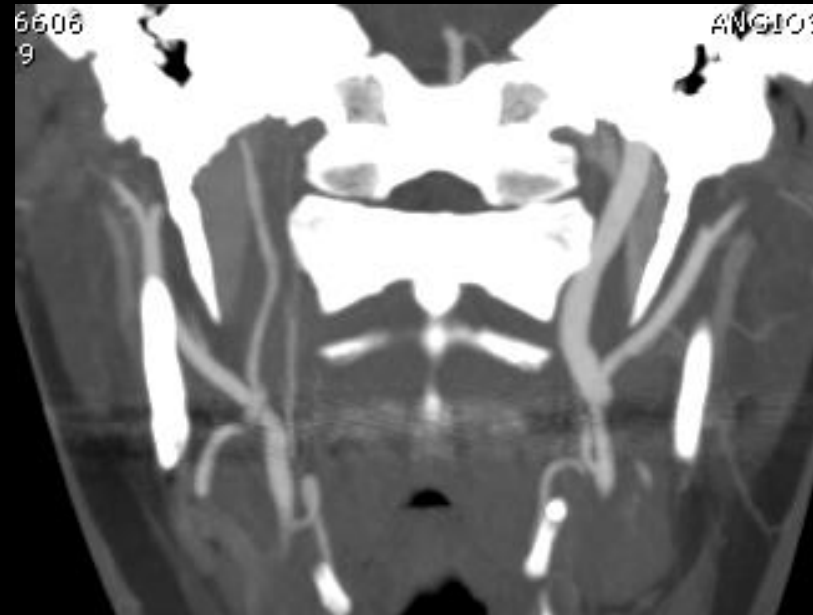

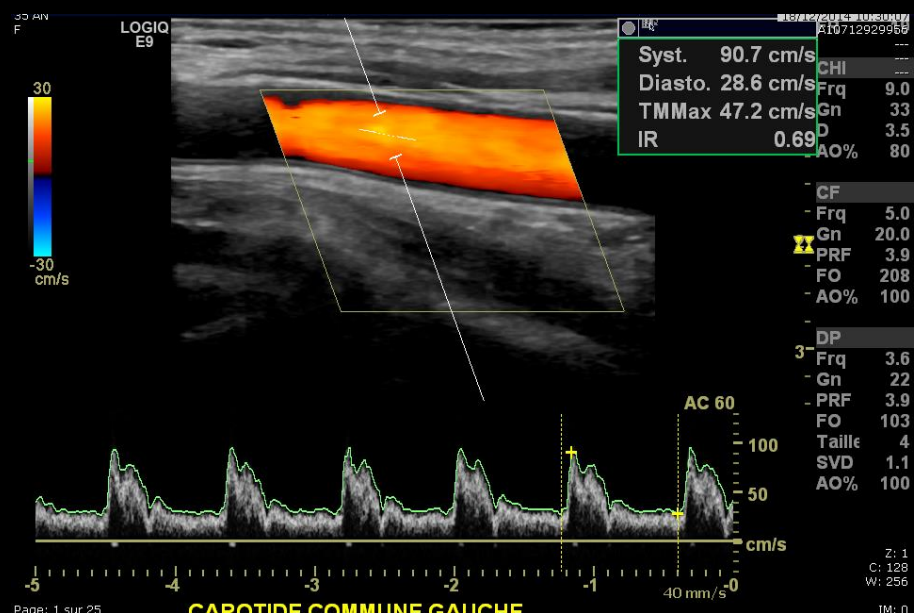

CAROTIDE COMMUNE GAUCHE



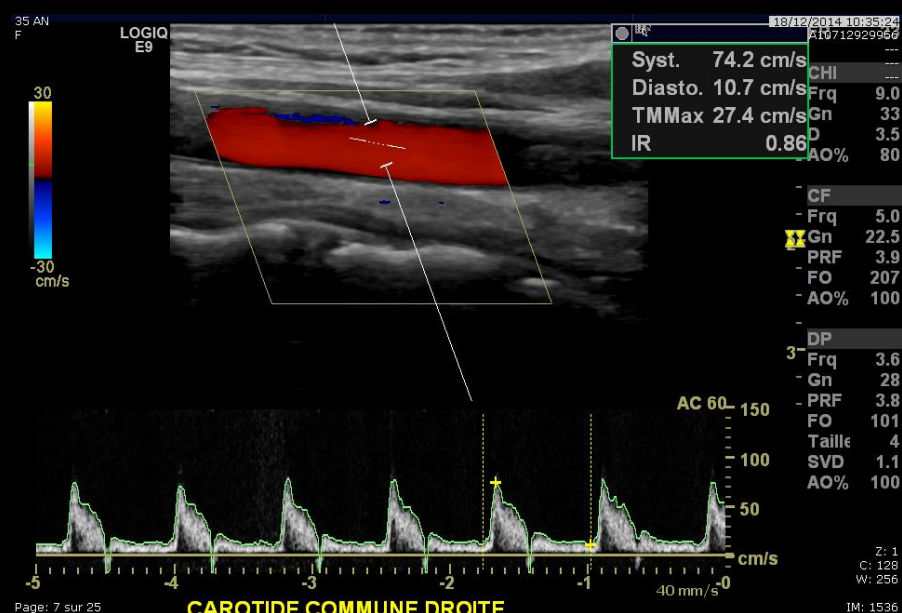

CAROTIDE COMMUNE DROITE



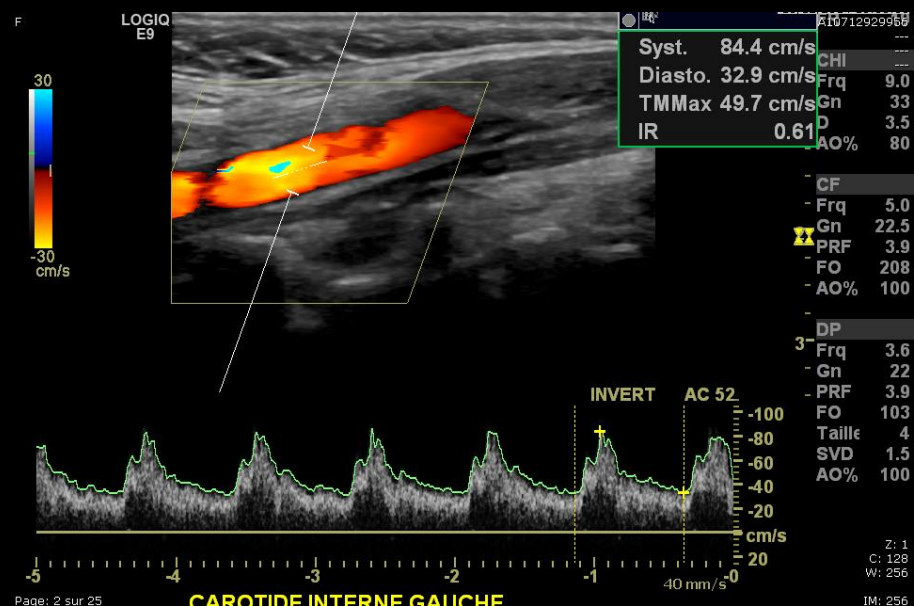

CAROTIDE INTERNE GAUCHE

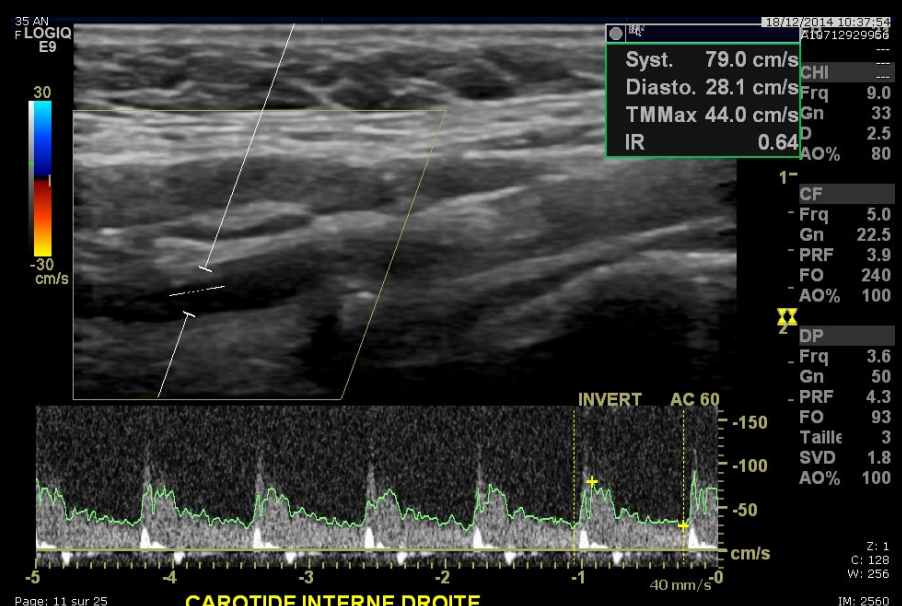

CAROTIDE INTERNE DROITE

Contrôle à 2 mois, angio IRM



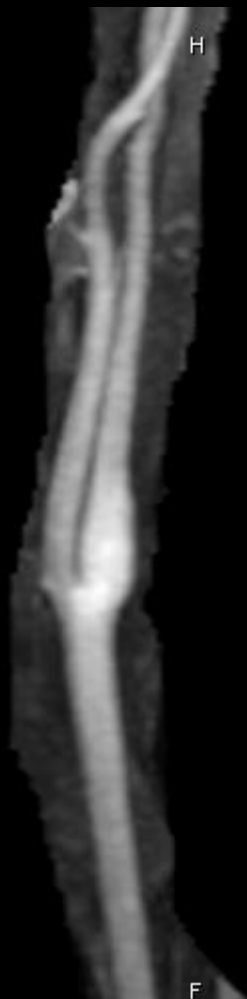

EFGRE

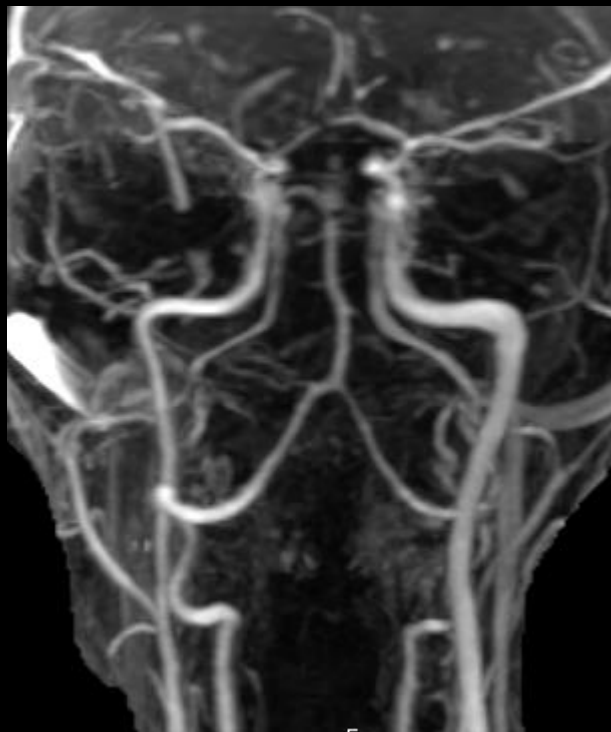

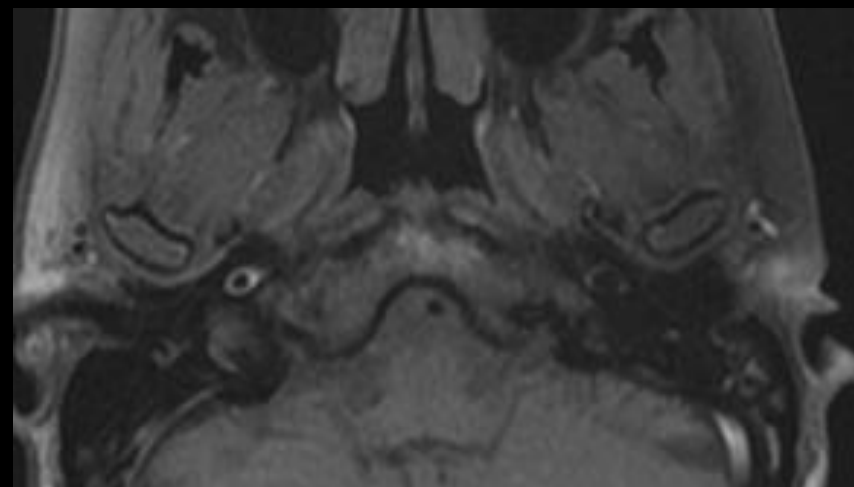

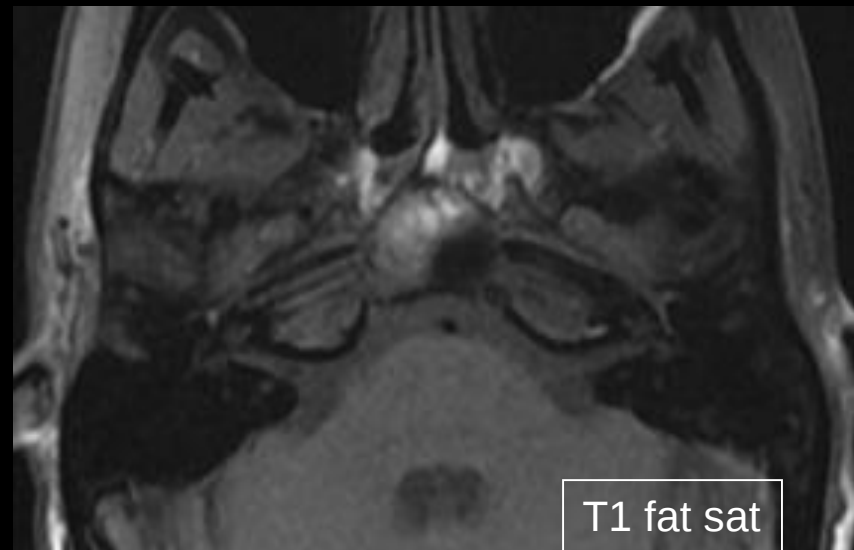

T1 fat sat

Bonne reperméabilisation de l'ACI droite

Persistance d'un hématome mural sous et intra pétreux

Femme de 49 ans, claudication intermittente droite depuis 15 jours, Doppler carotidien



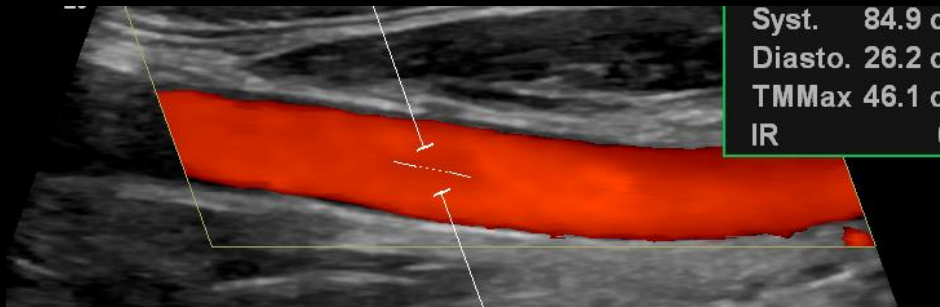

ACC

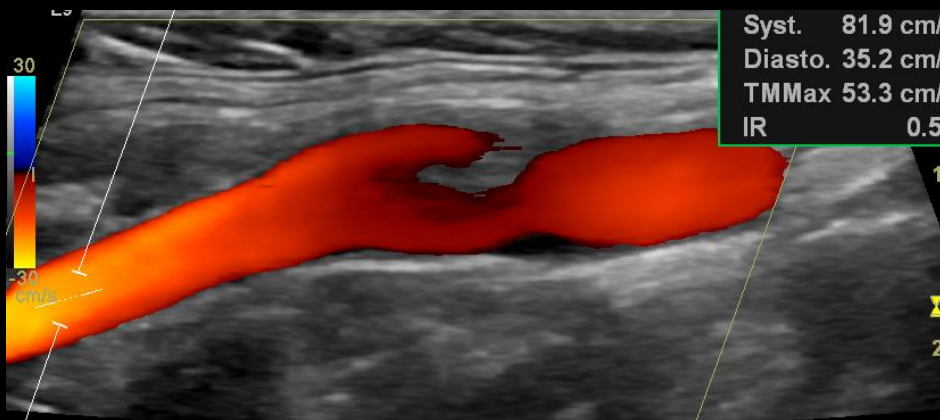

Bulbe



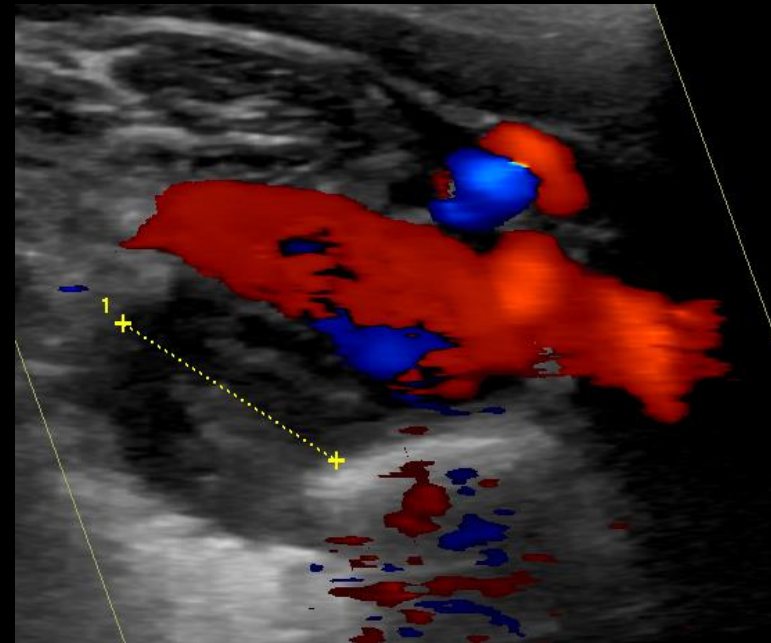

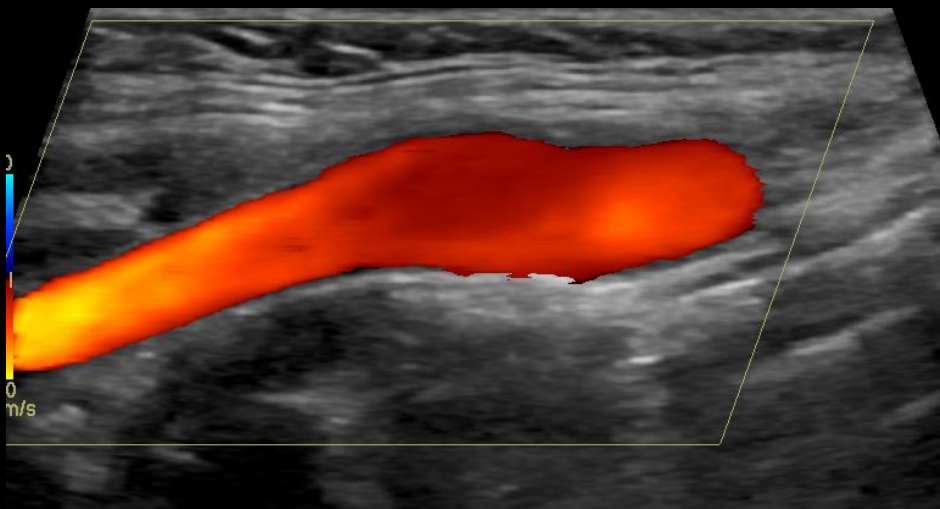

ACI

Artères carotides sans particularité
Lésion hypoéchogène sous clavière
droite : ADP ?

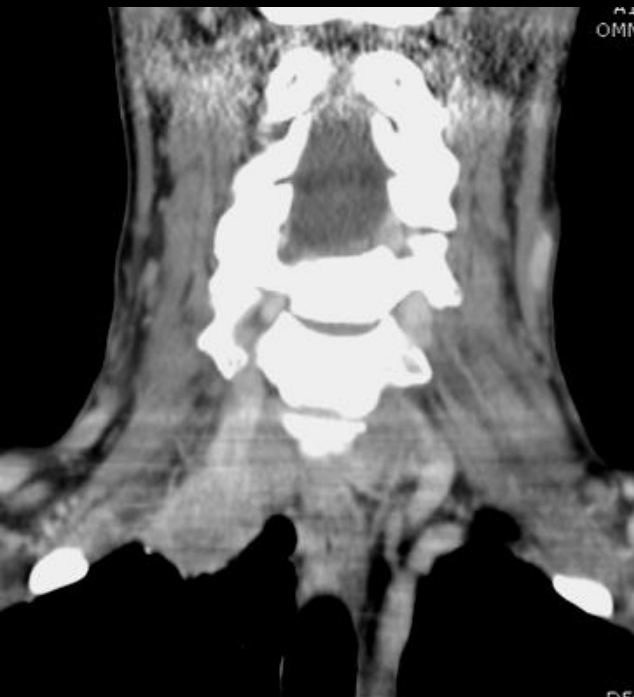

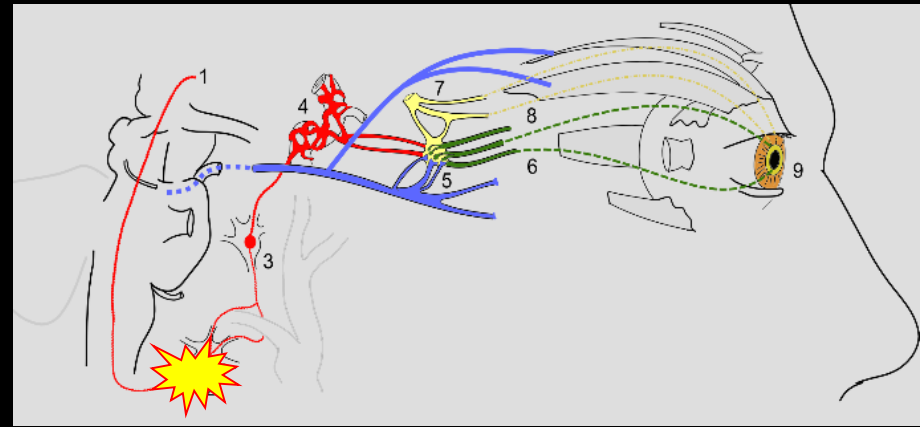

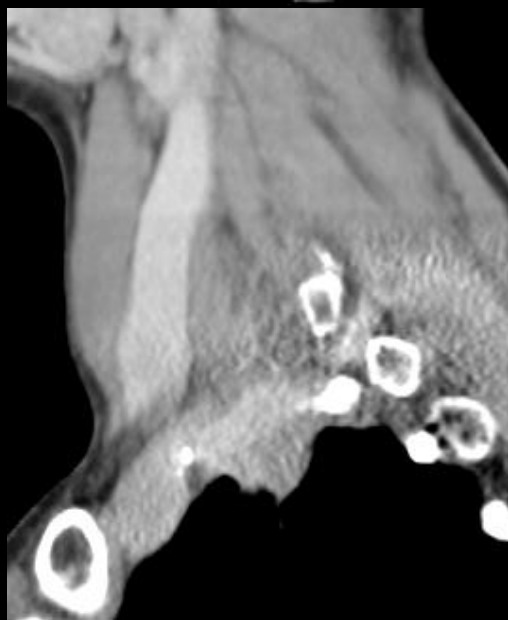

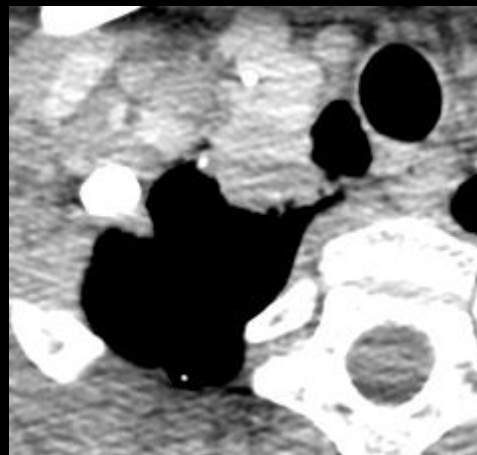

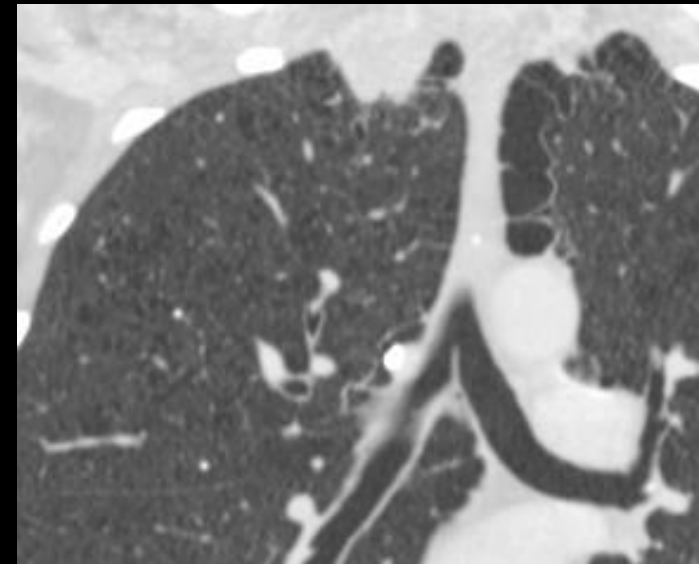

Lésion tumorale de l'apex pulmonaire droit envahissant la plèvre pariétale, venant au contact de l'artère subclavière

Garçon de 10 mois, claudication horner droite et masse cervicale à la palpation

Echographie cervicale



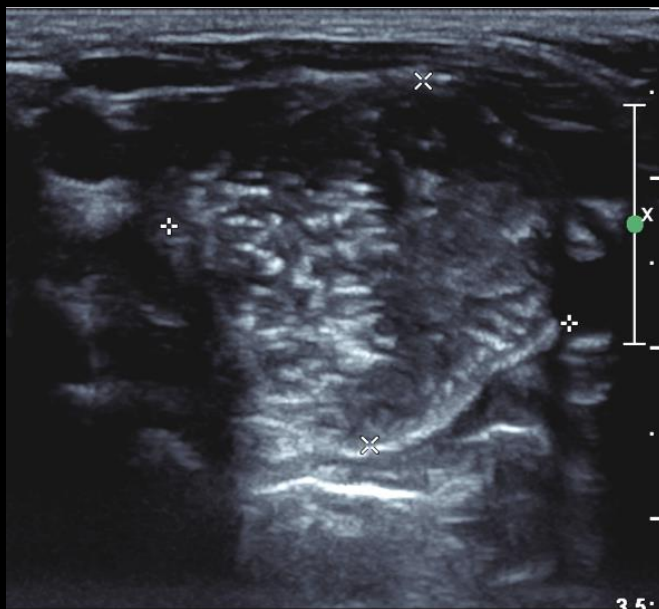

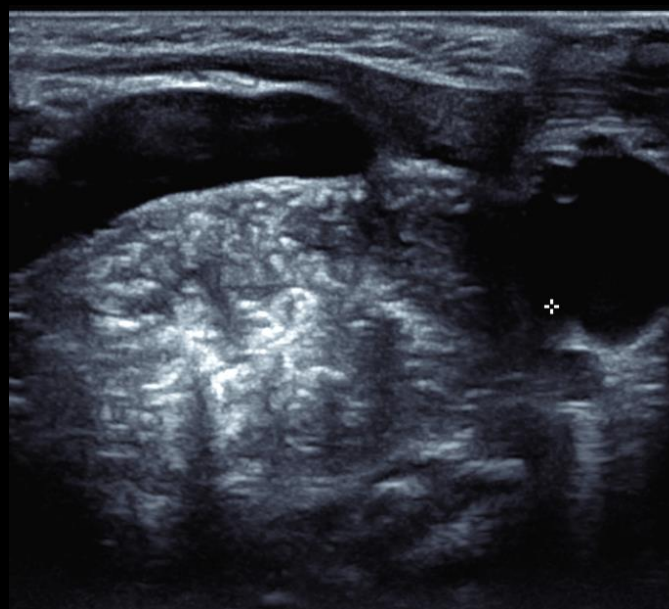

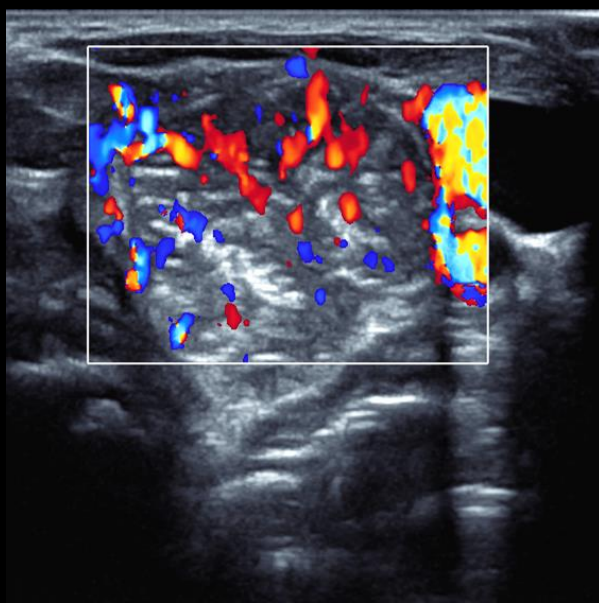

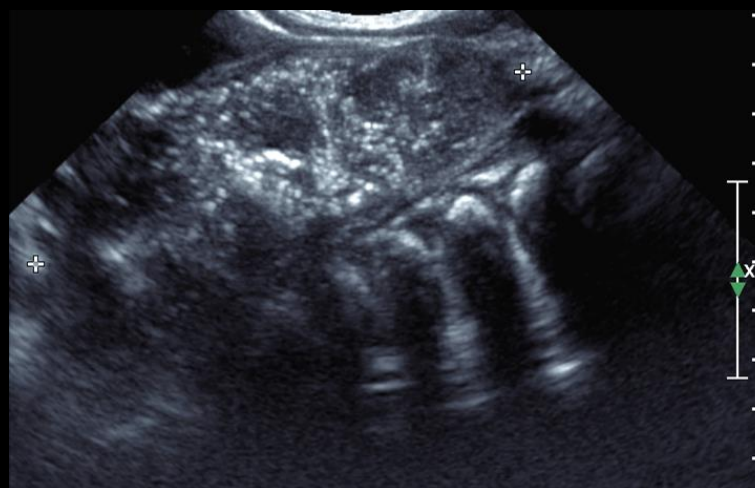

TDM injecté d'emblée



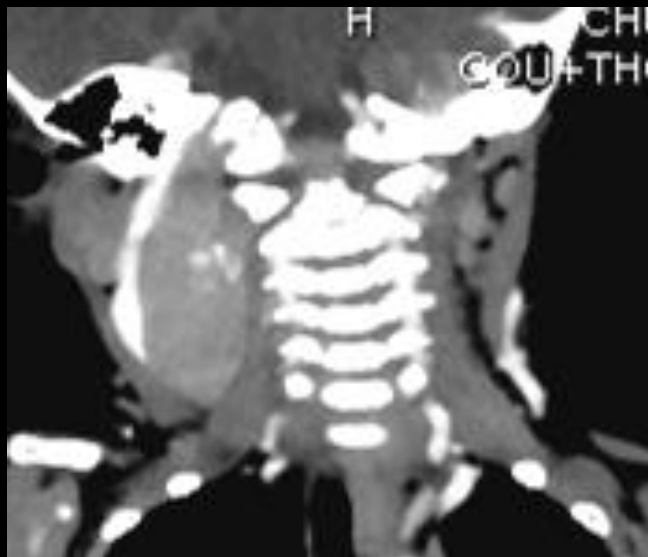

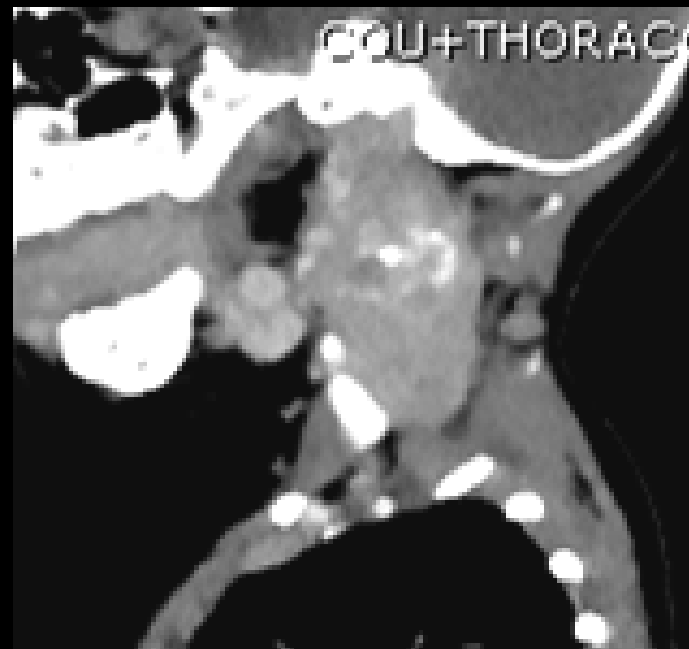

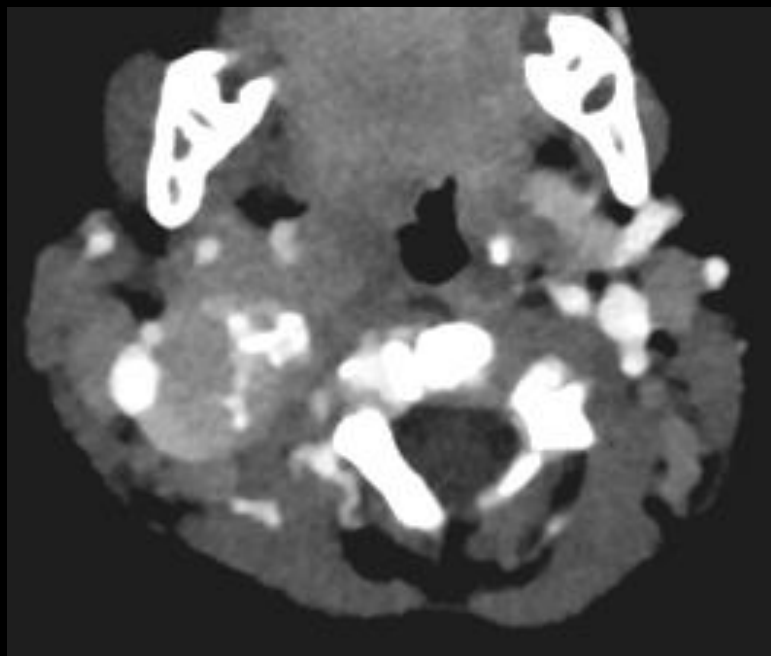

Tumeur latéro cervicale droite, refoulant
l'axe jugulo carotidien
Prise de contraste hétérogène, calcifications



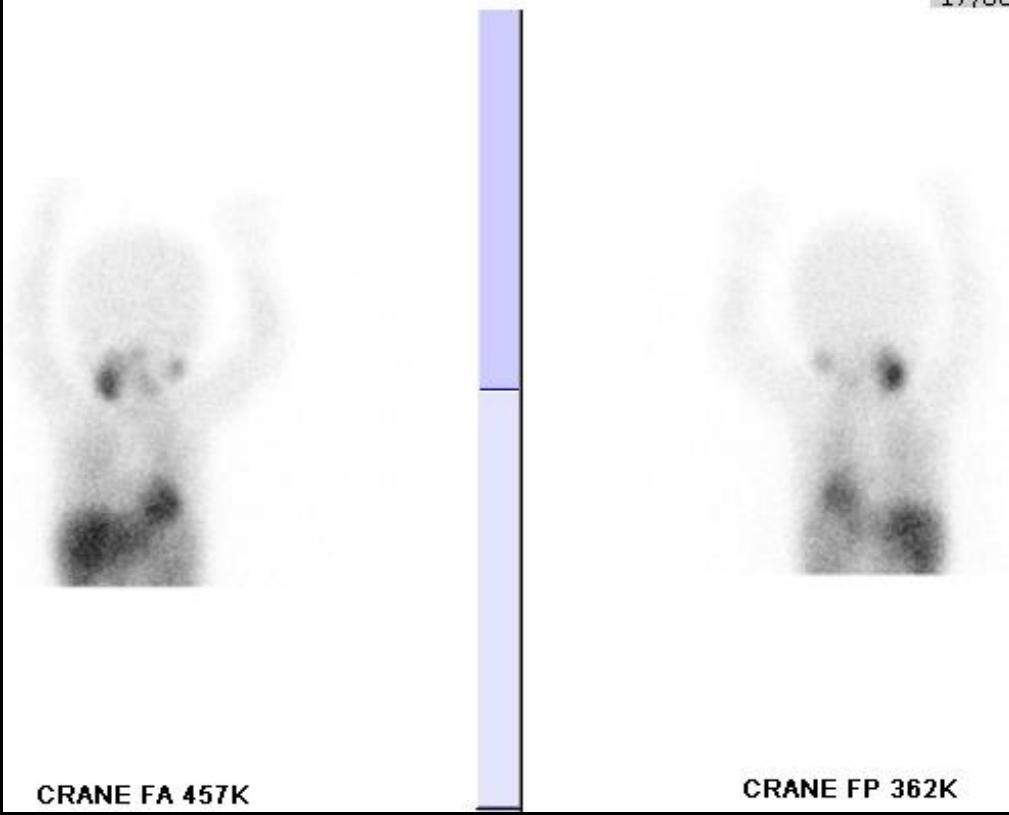

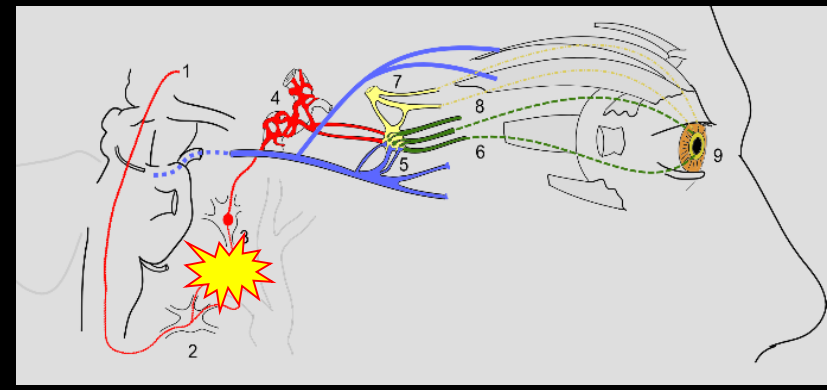

Hyperfixation au MIBG

Augmentation des catécholamines urinaires

→ Neuroblastome cervical

Homme de 54 ans, déficit de début brutal : claudication horner gauche, vertiges, syndrome cérébelleux et paralysie faciale (?) gauche

Diffusion



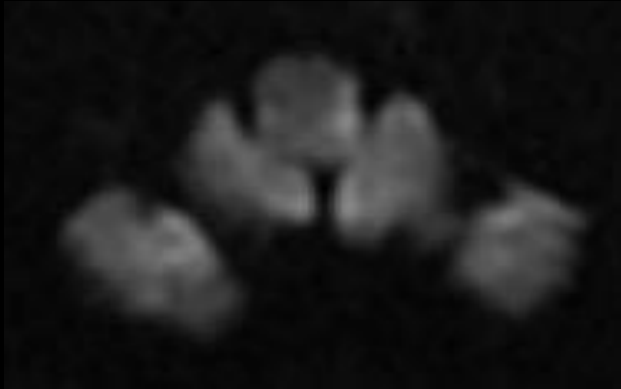

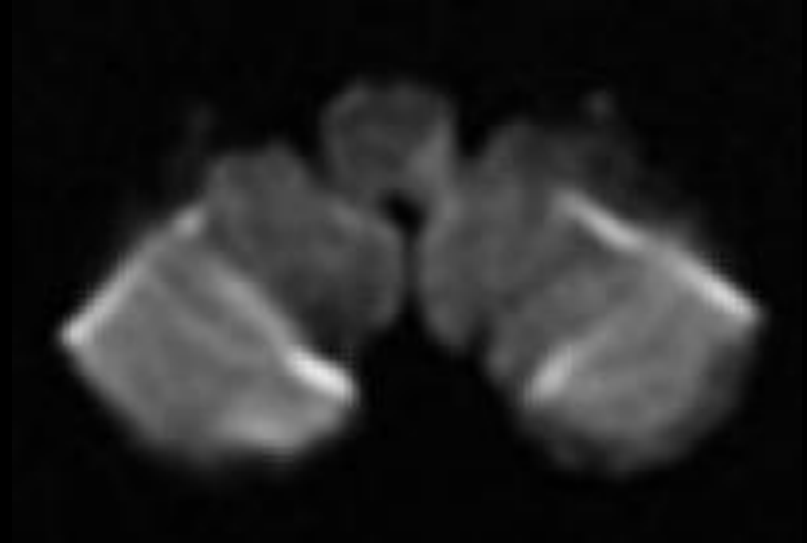

ADC



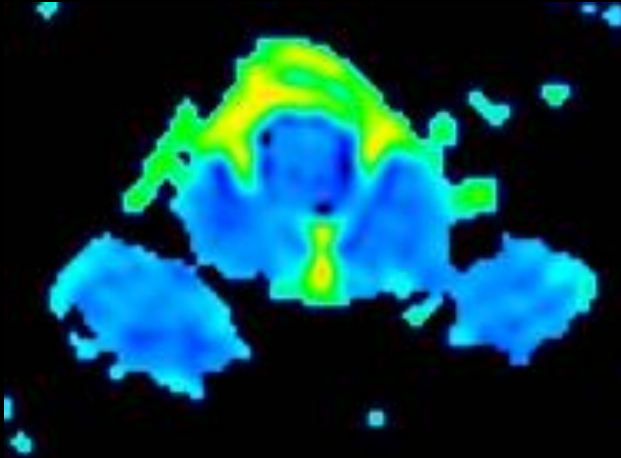

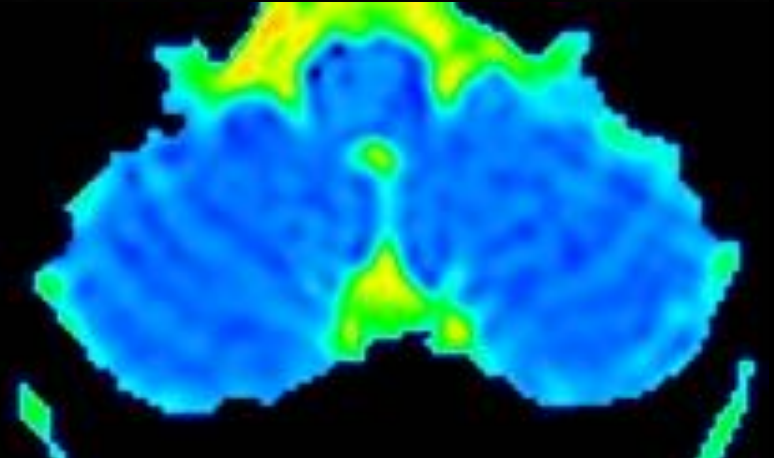

Lésion ischémique du territoire rétro olivaire gauche



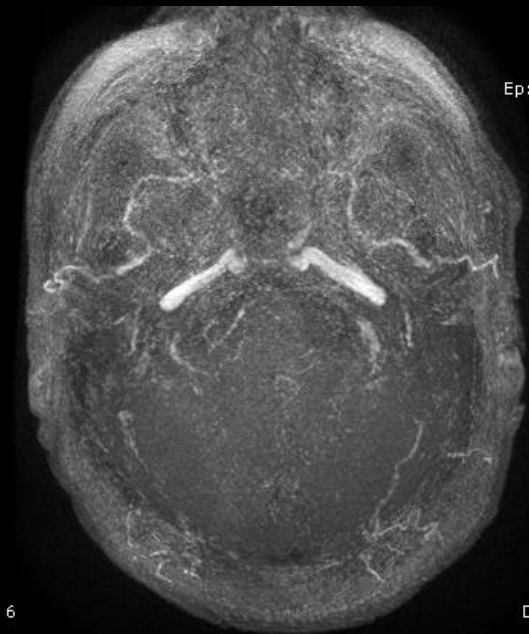

3D TOF



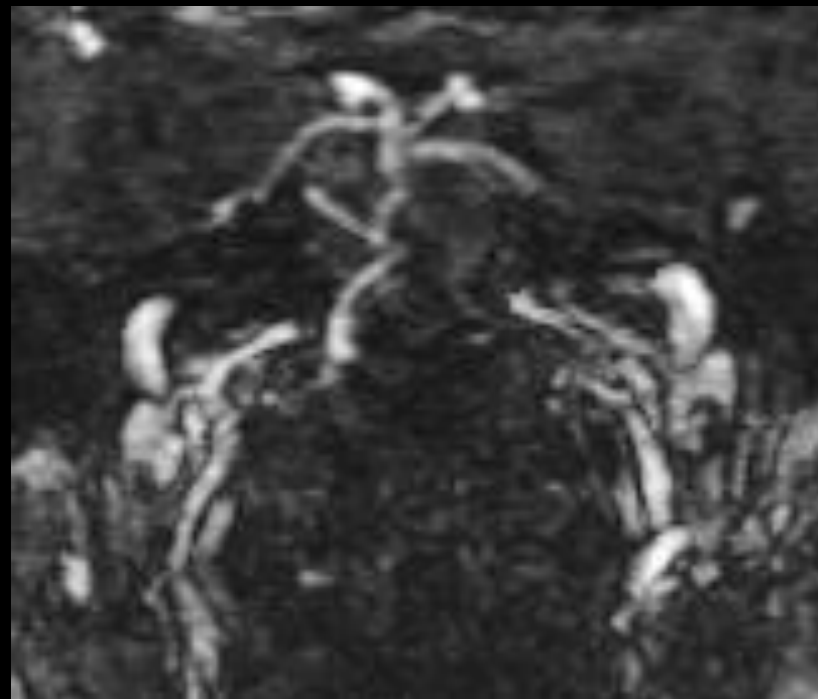

EFGRE

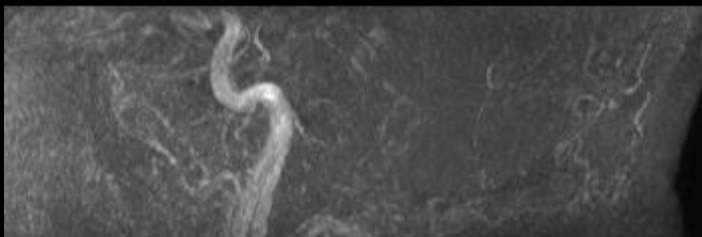

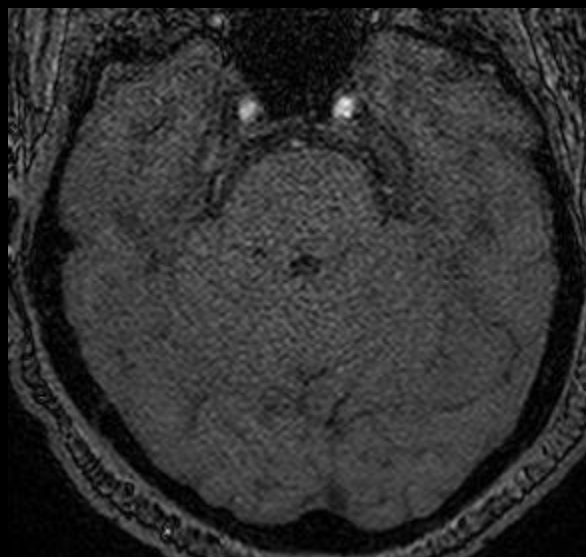

Occlusion de l'artère
vertébrale gauche
Tronc basillaire grêle

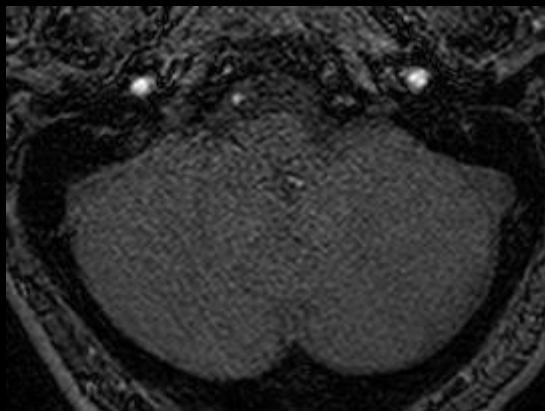

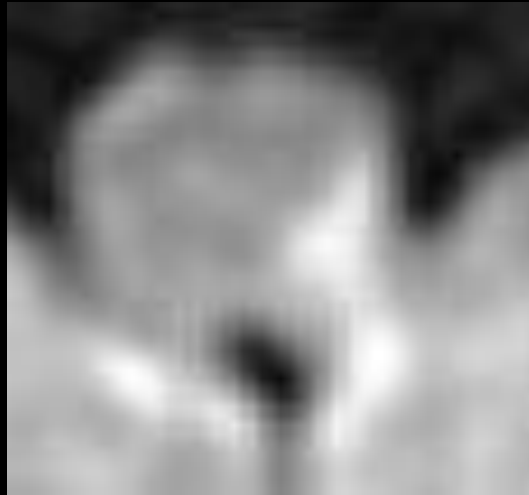

→ Syndrome de Wallenberg



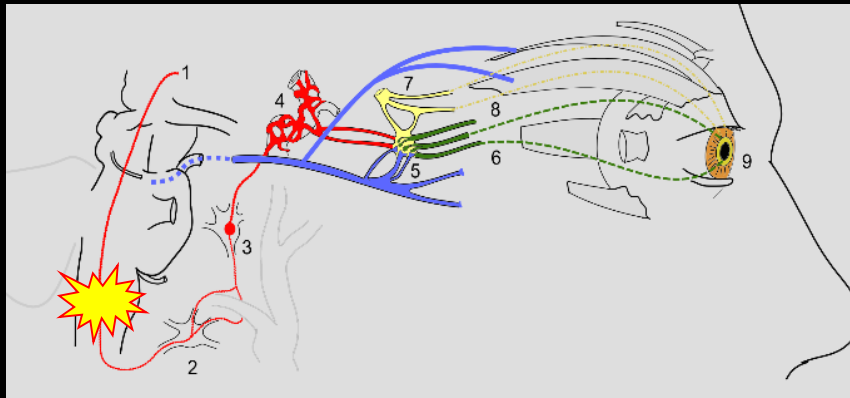

Homme de 36 ans, céphalées et vertiges brutaux, claudication horner gauche incomplet (myosis et énoptalmie)



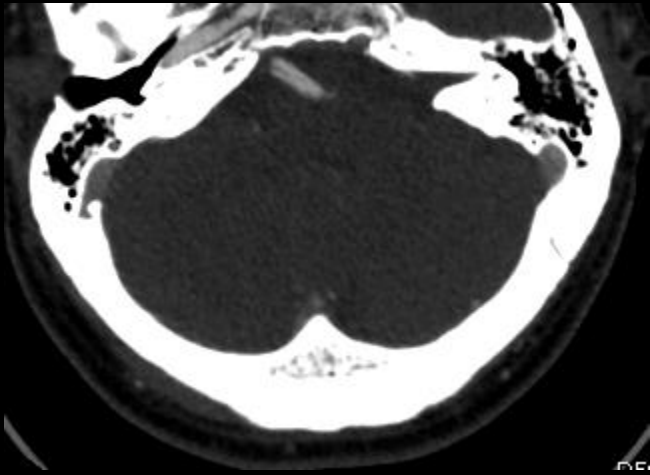

Angio TDM



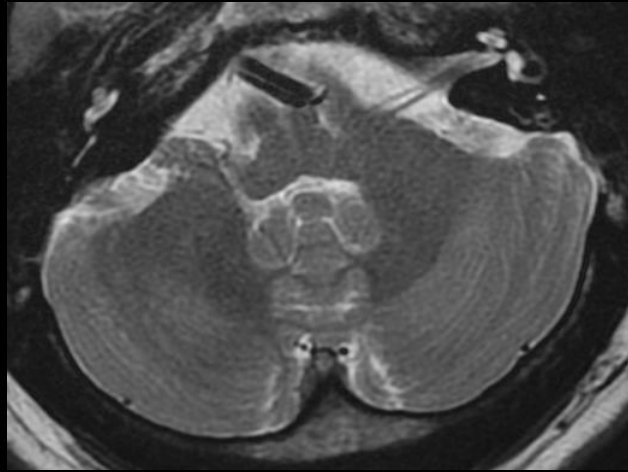

T2



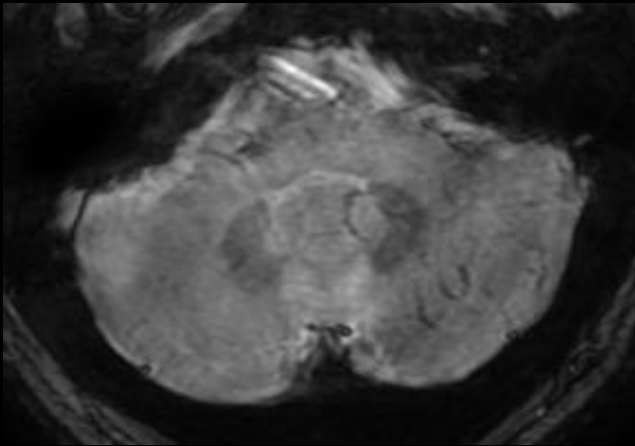

SWAN



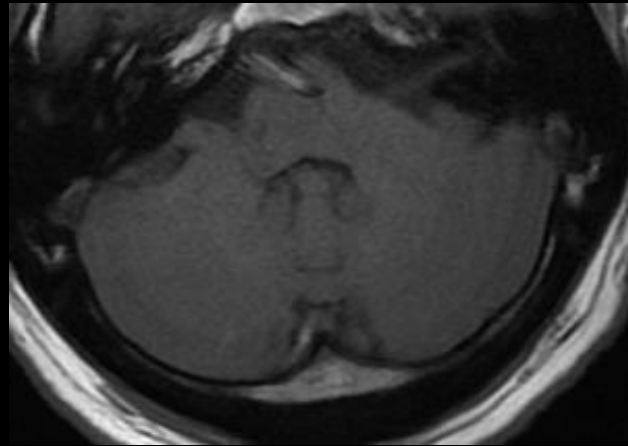

T1



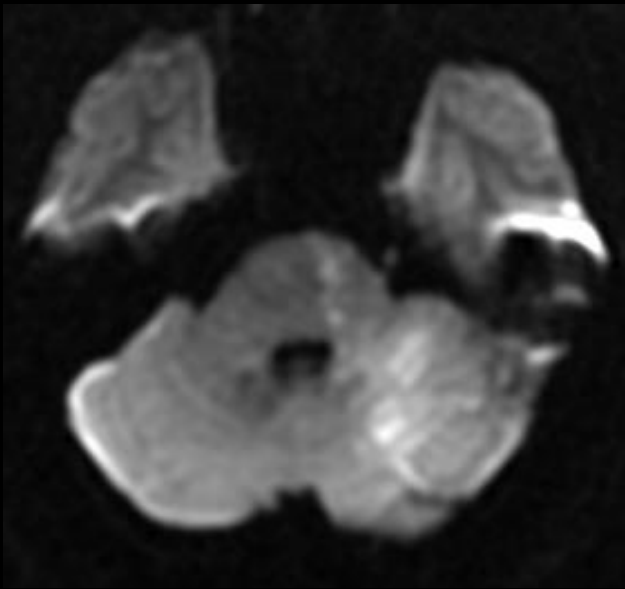

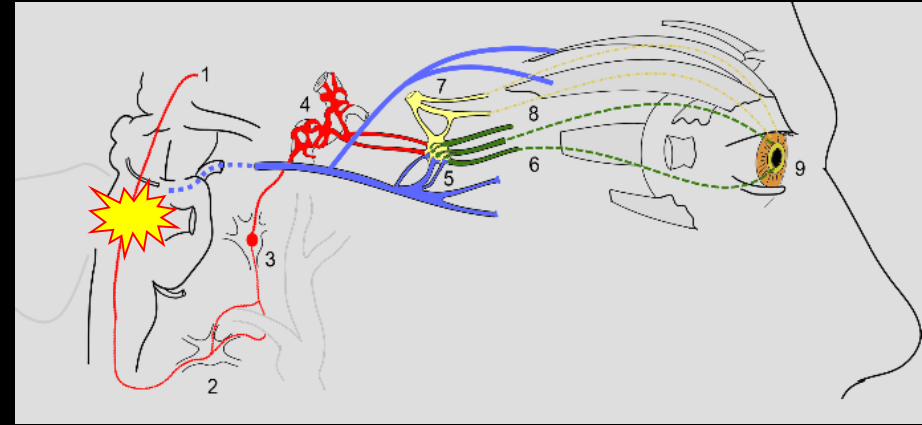

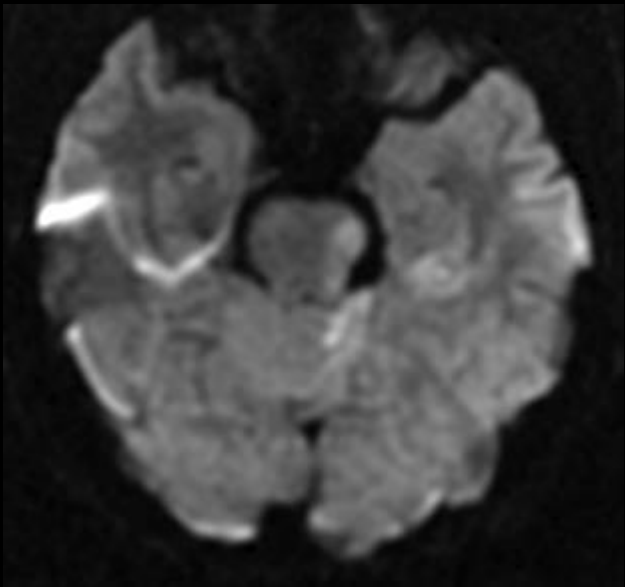

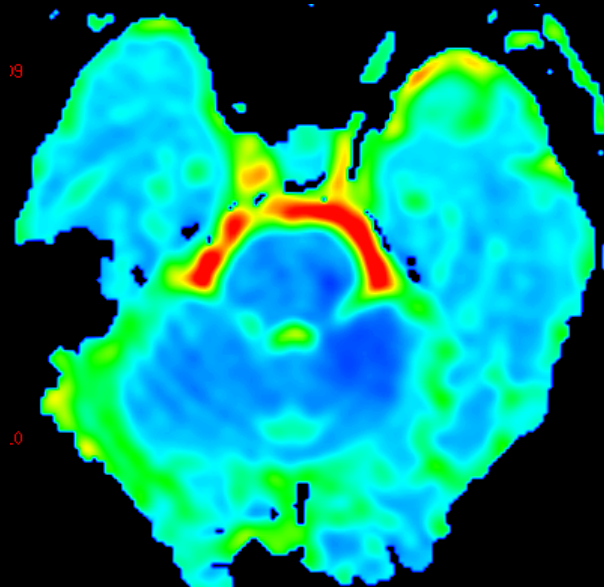

Diffusion

ADC

Lésions ischémiques
récentes protubéro
mésencéphaliques et
cérébelleuses
supérieures gauches



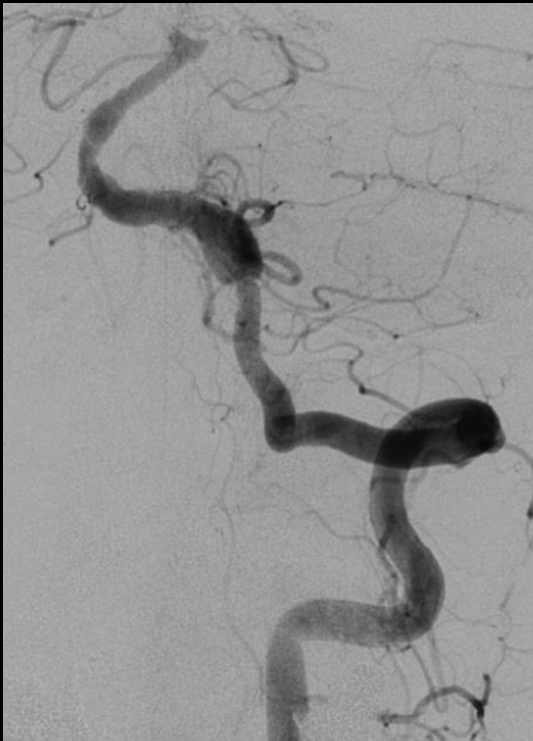

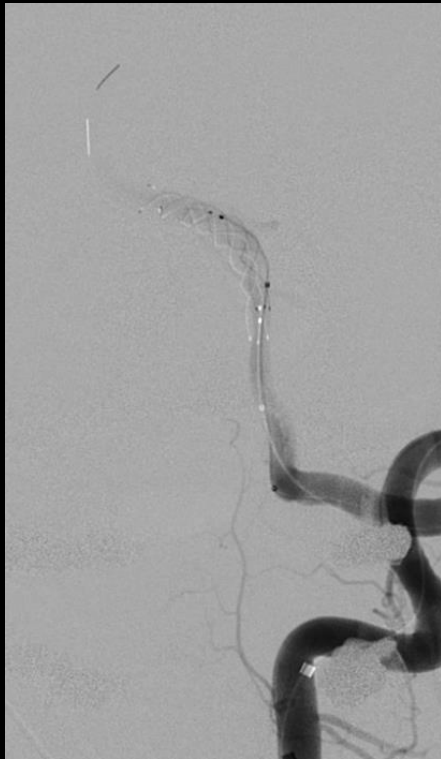

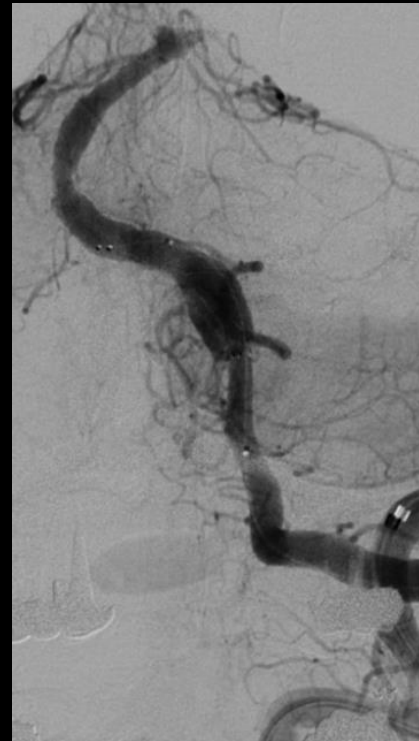

Angiographie et pose de stent



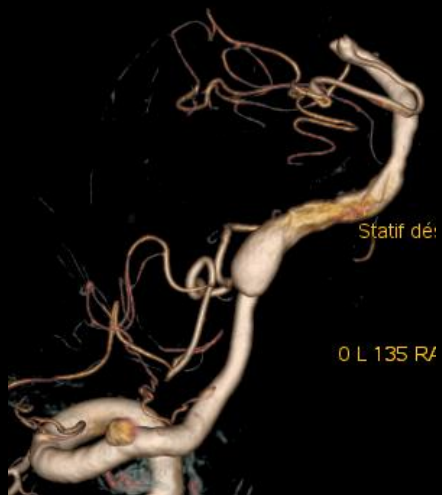

Angioscanner



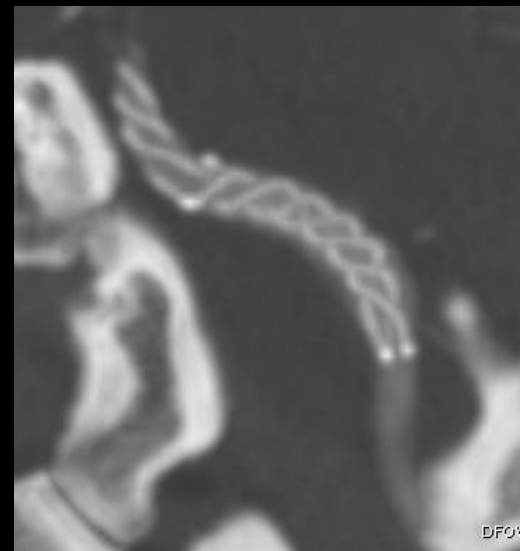

Dégradation neurologique 2 semaines plus tard



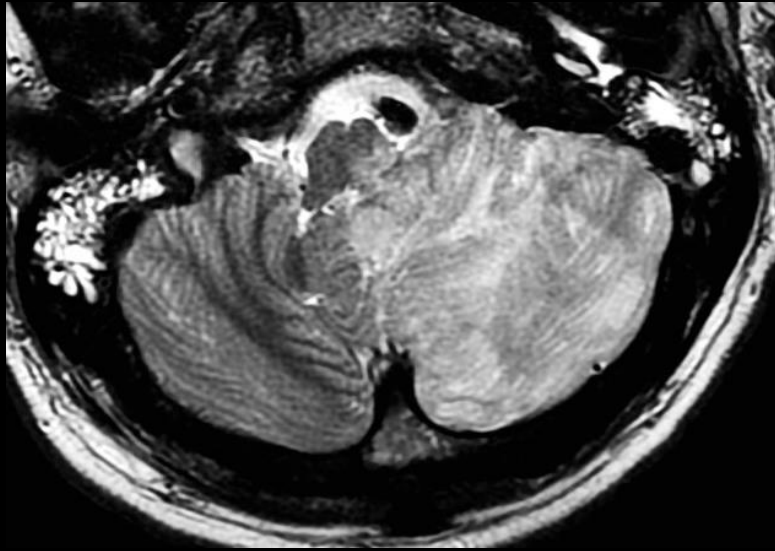

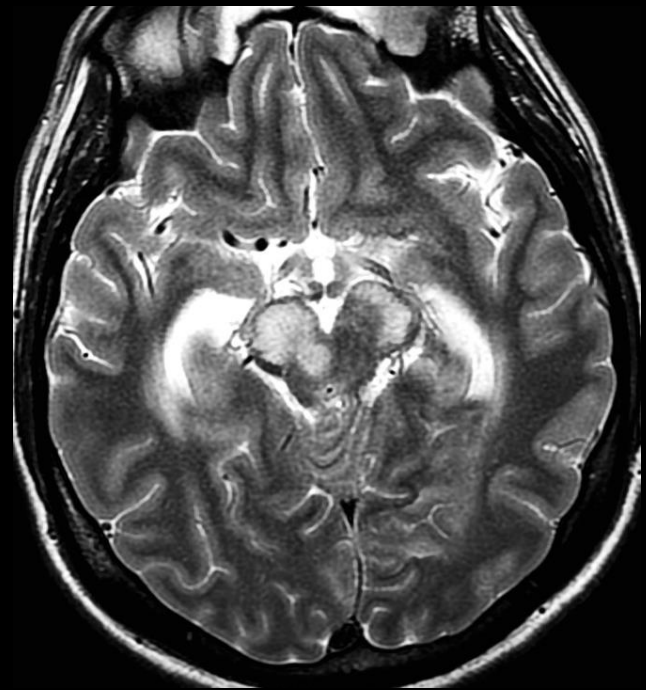

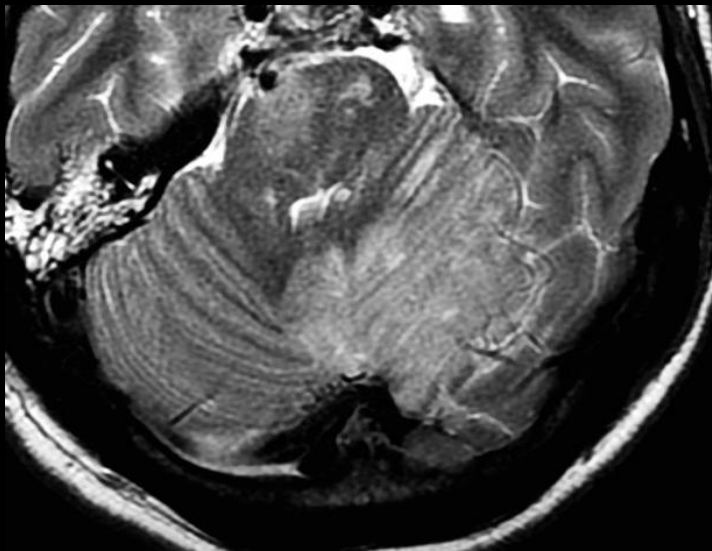

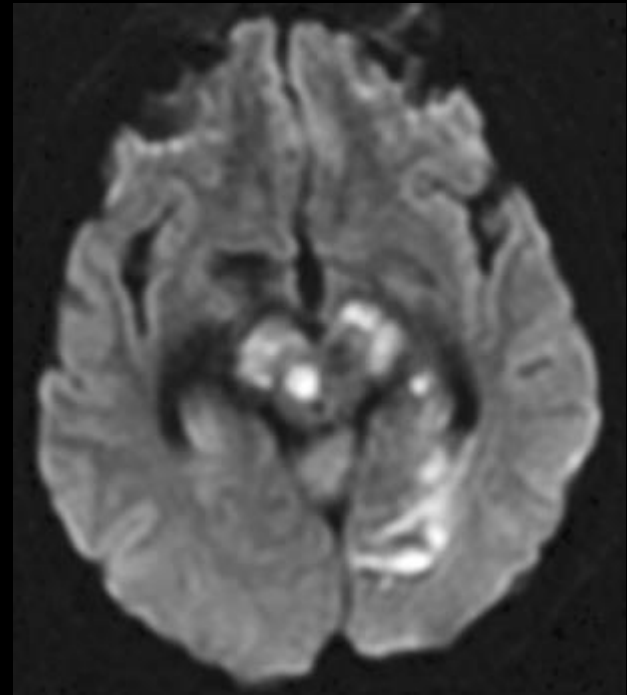

Take Home Messages

- Syndrome de Claude Bernard-Horner : ptosis – myosis – énoptalmie
- Si CBH aigu et/ou douleur cervicale : **dissection carotidienne ++**
- Si **chronique** : tumeur de l'apex, ORL, ADP
- **Enfant : neuroblastome**

